



# MR armbåge

---

Pawel Szaro, MD, PhD



# Strukturer:

- Biceps tendon
- Triceps tendon
- Common flexor tendon
- Common extensor tendon
- Brachialis tendon

Synovial fringe

- Radial Collateral Ligament Complex
  - lateral ulnar collateral ligament
  - annular ligament
  - lateral collateral ligament
- Ulnar Collateral Ligament Complex
  - anterior bundle
  - posterior bundle
  - transverse bundle

# Pitfall



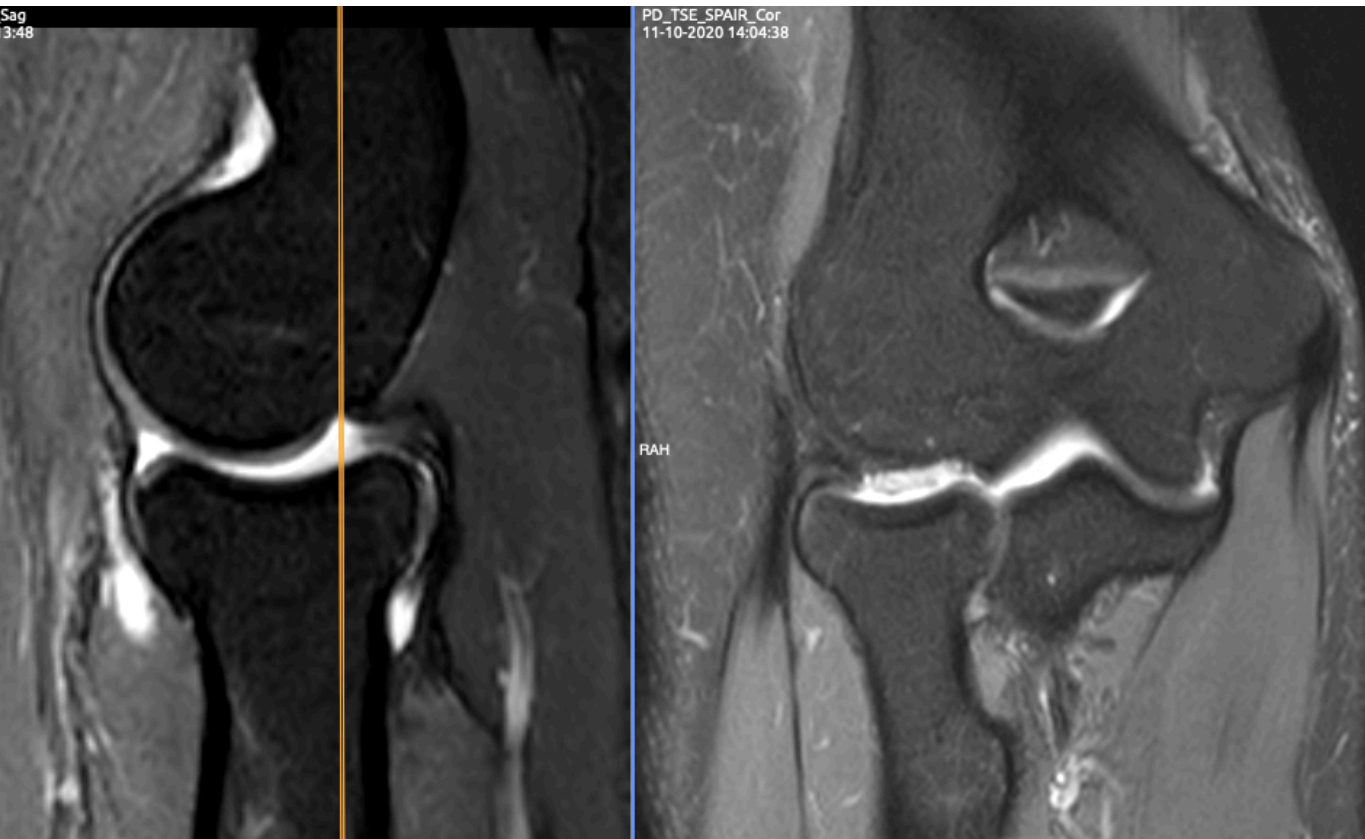

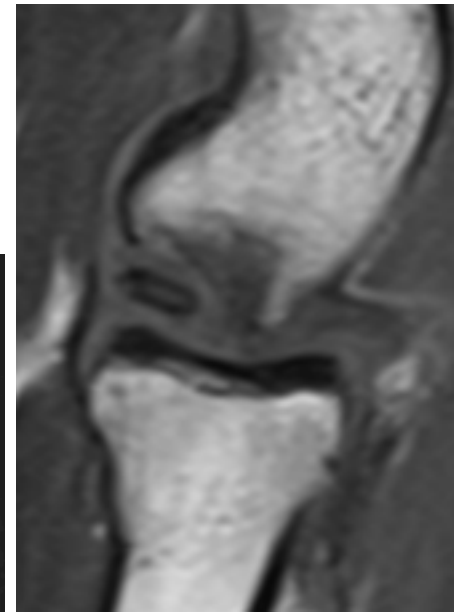

Patologi:



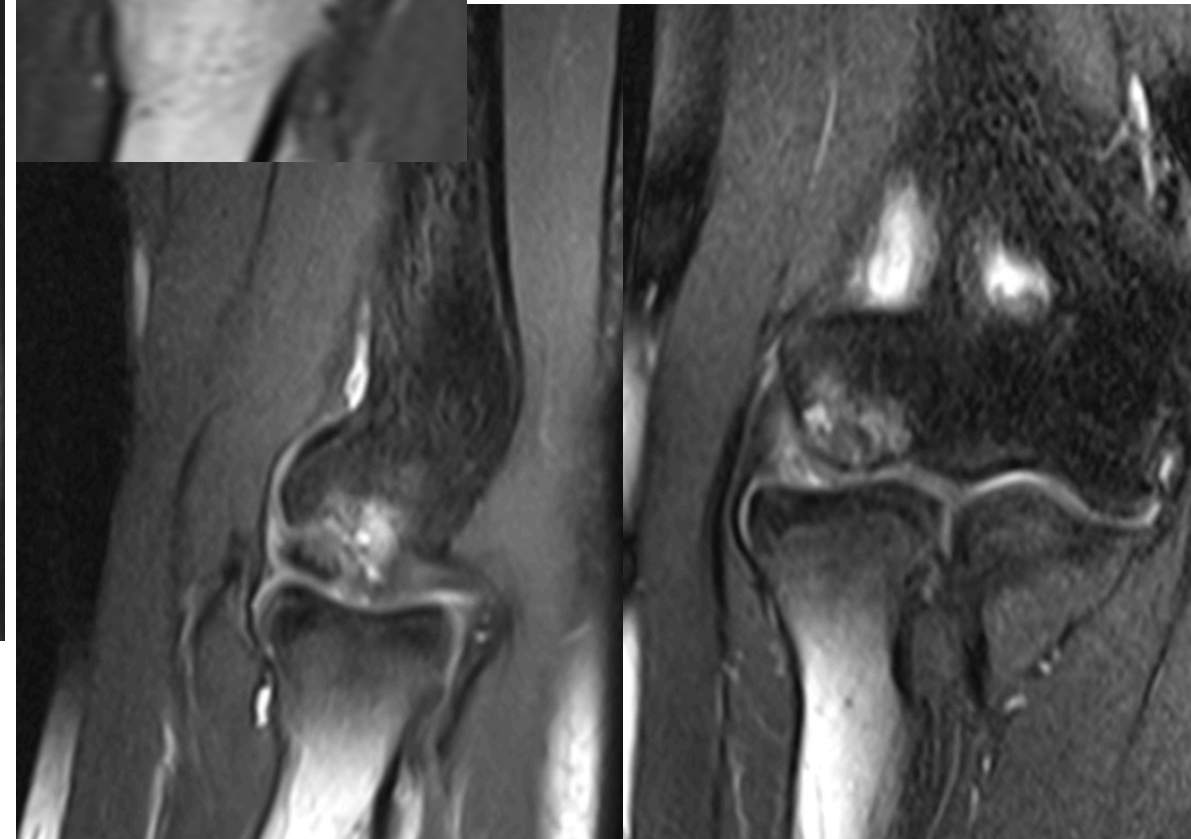

# Synovial fringe



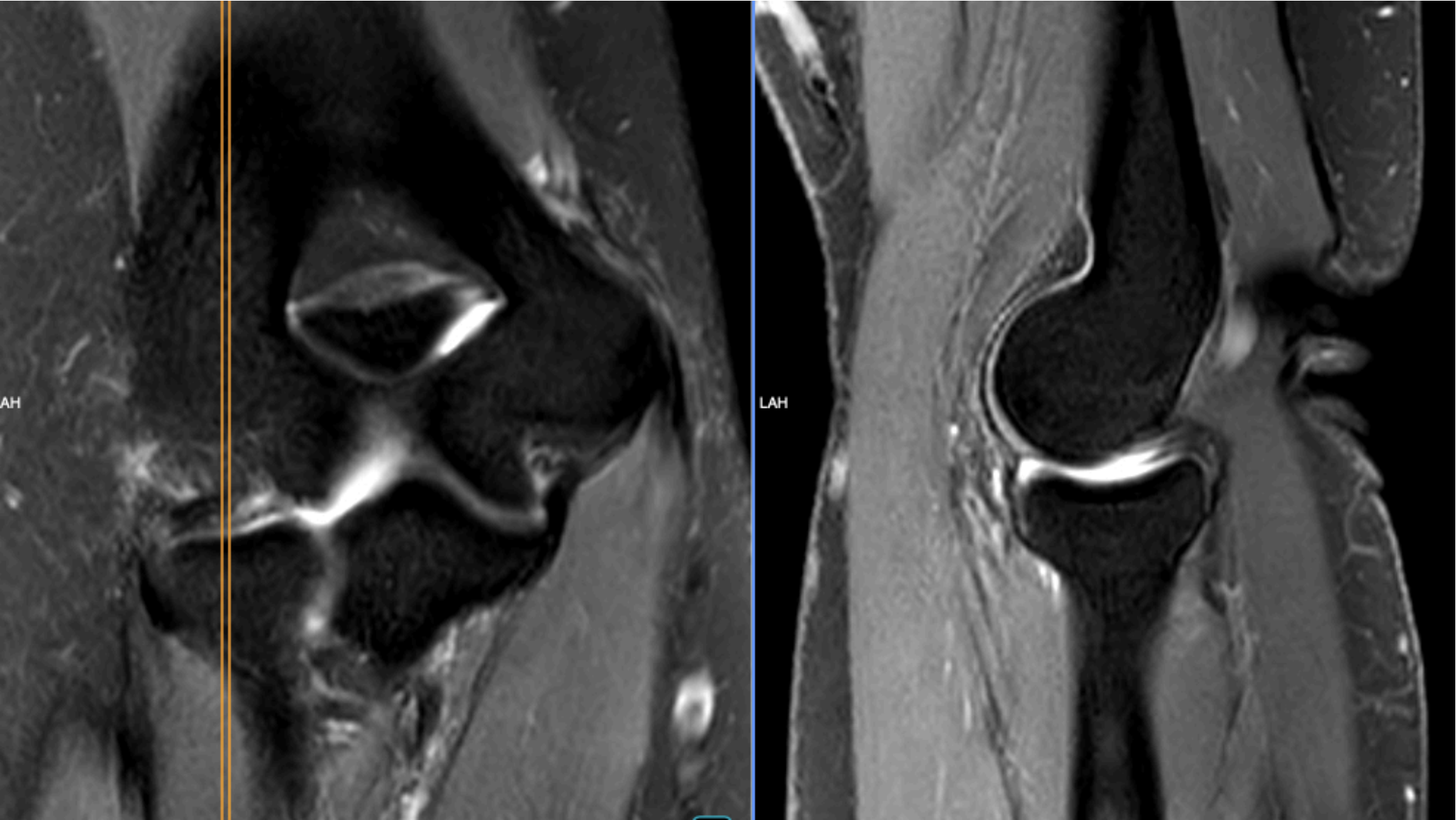

# Ulnar collateral ligament complex

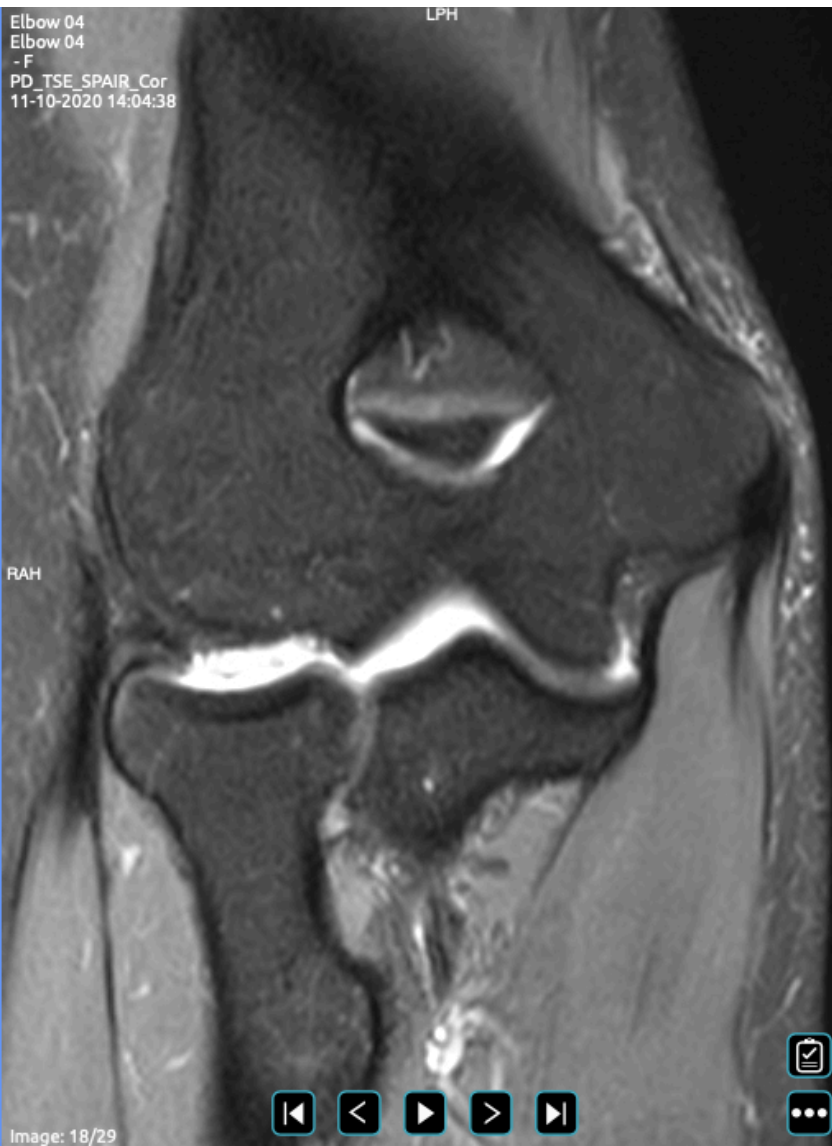

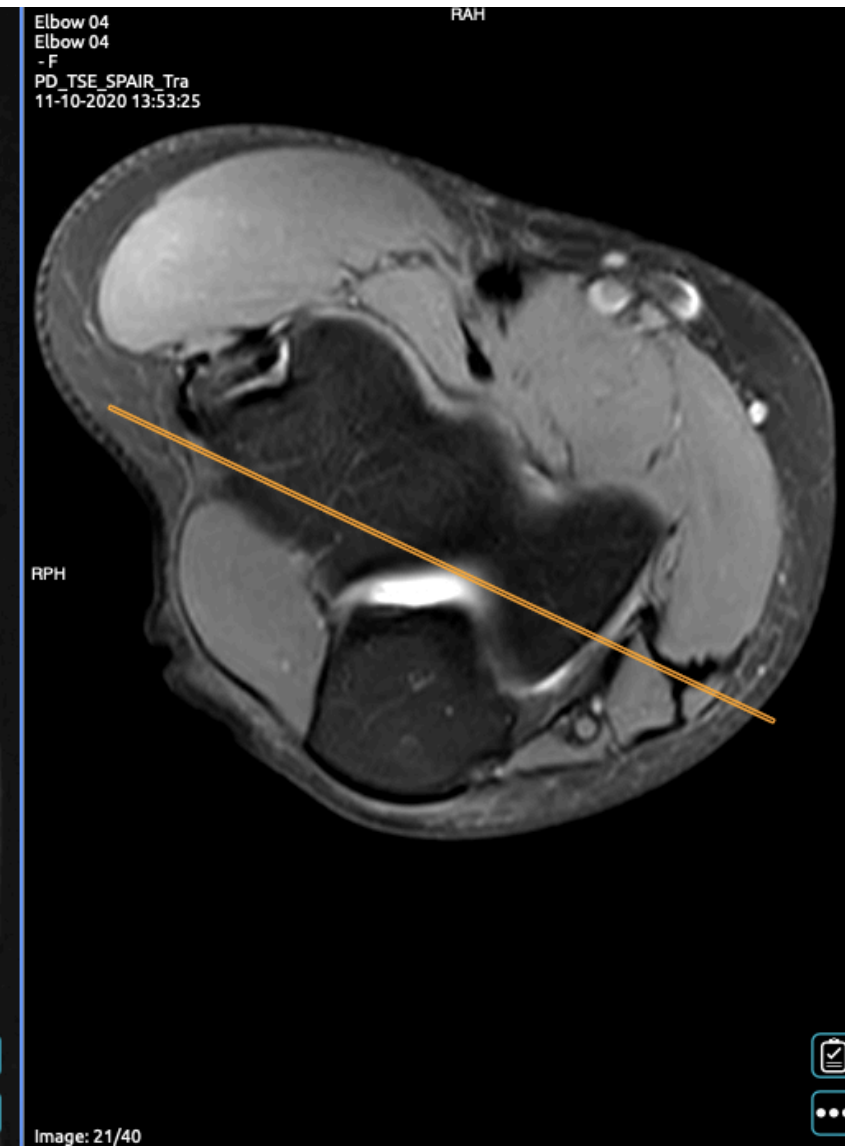

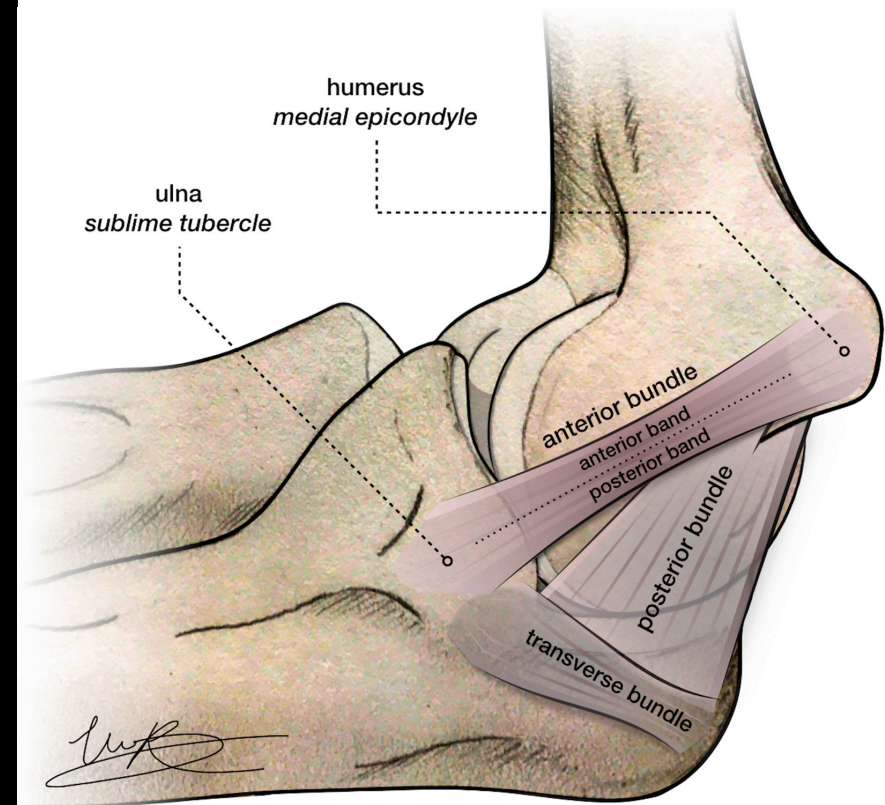

# Ulnar collateral ligament complex



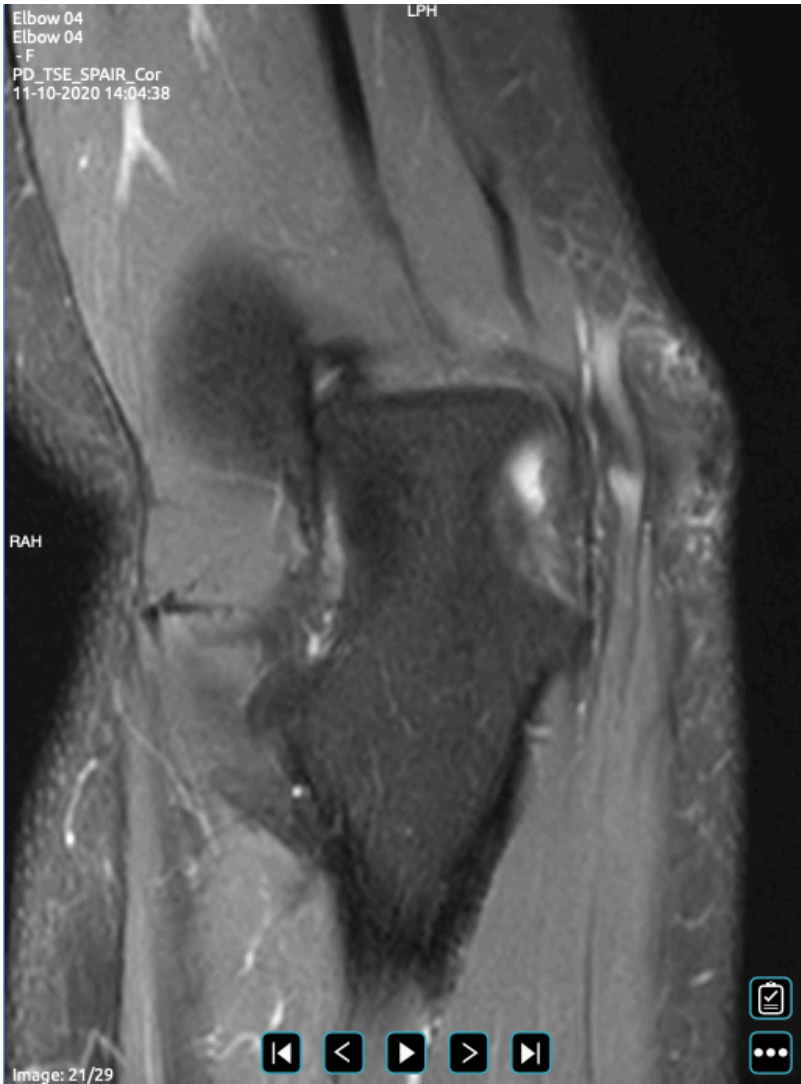

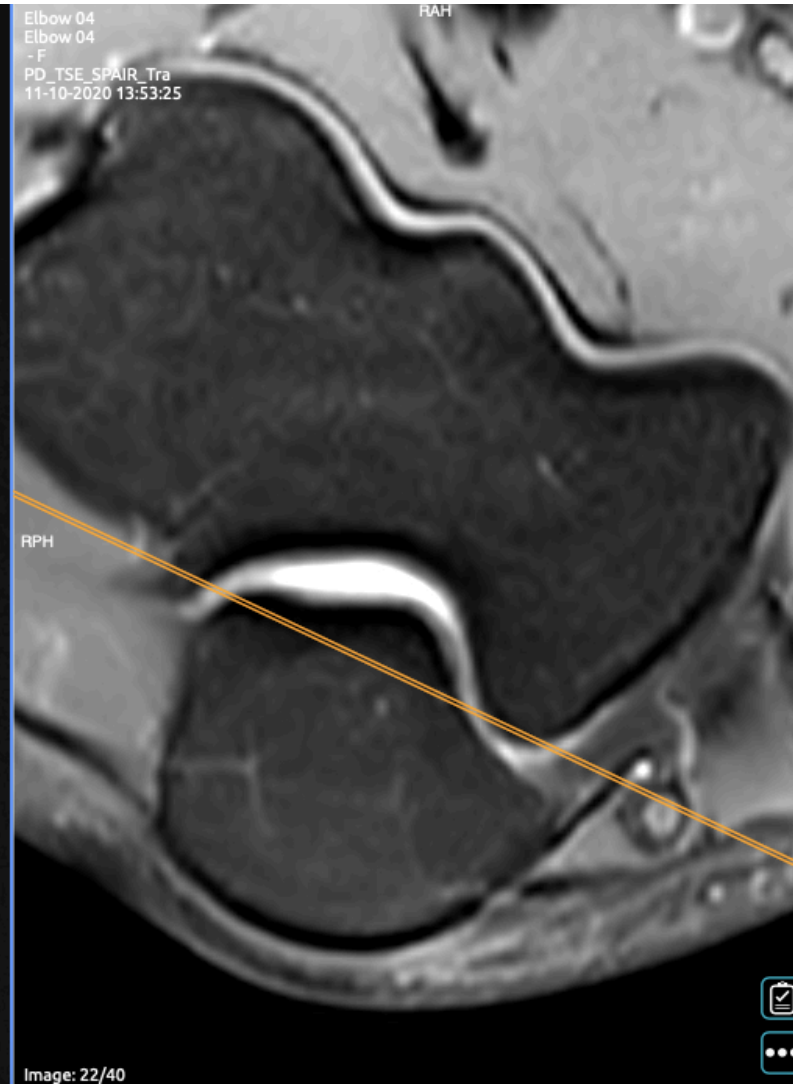

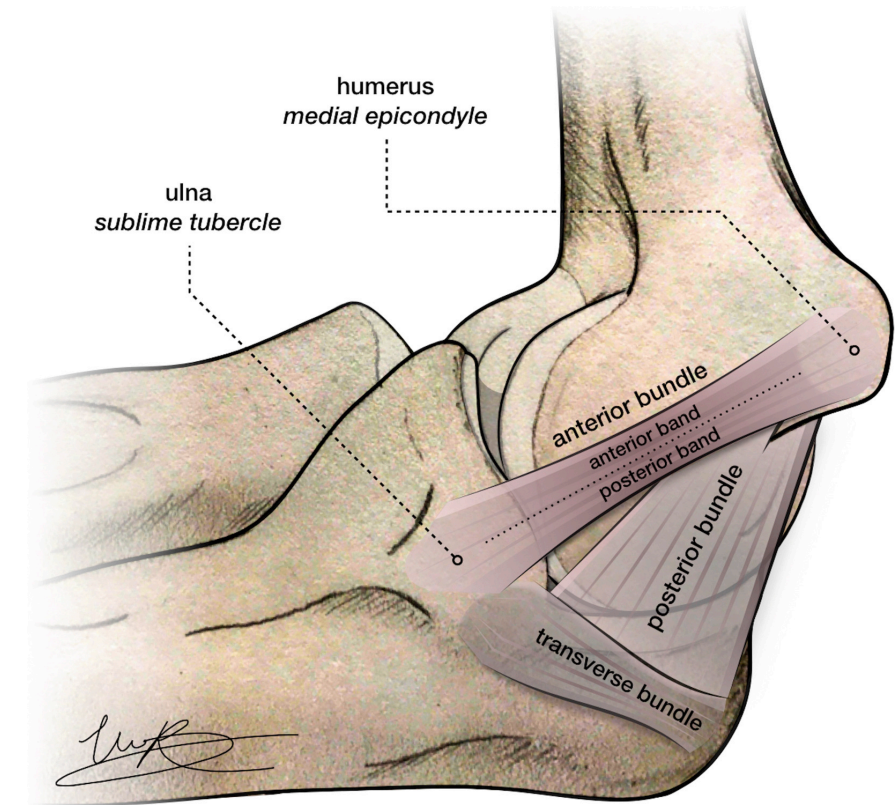

# “Lateral” ligament (complex)

annular ligament



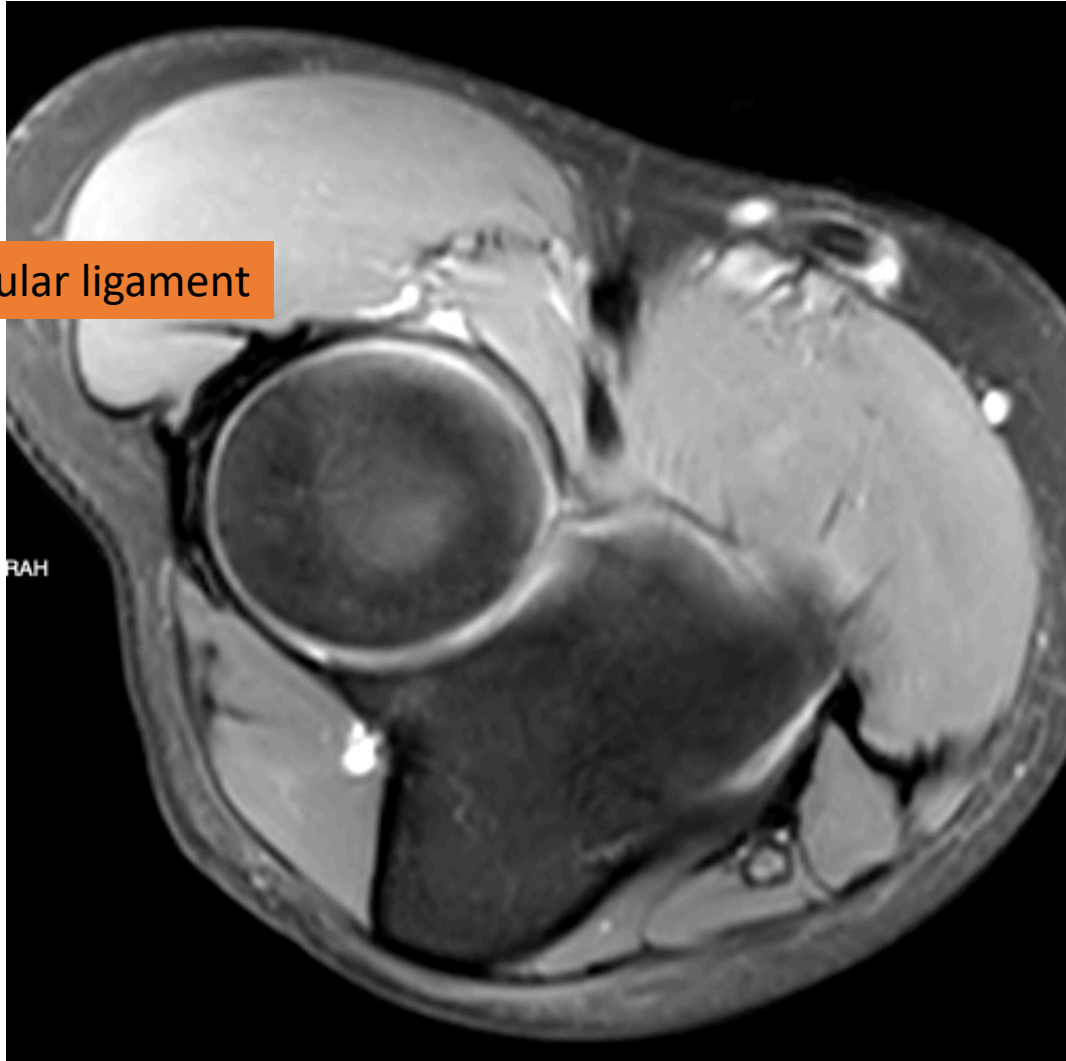

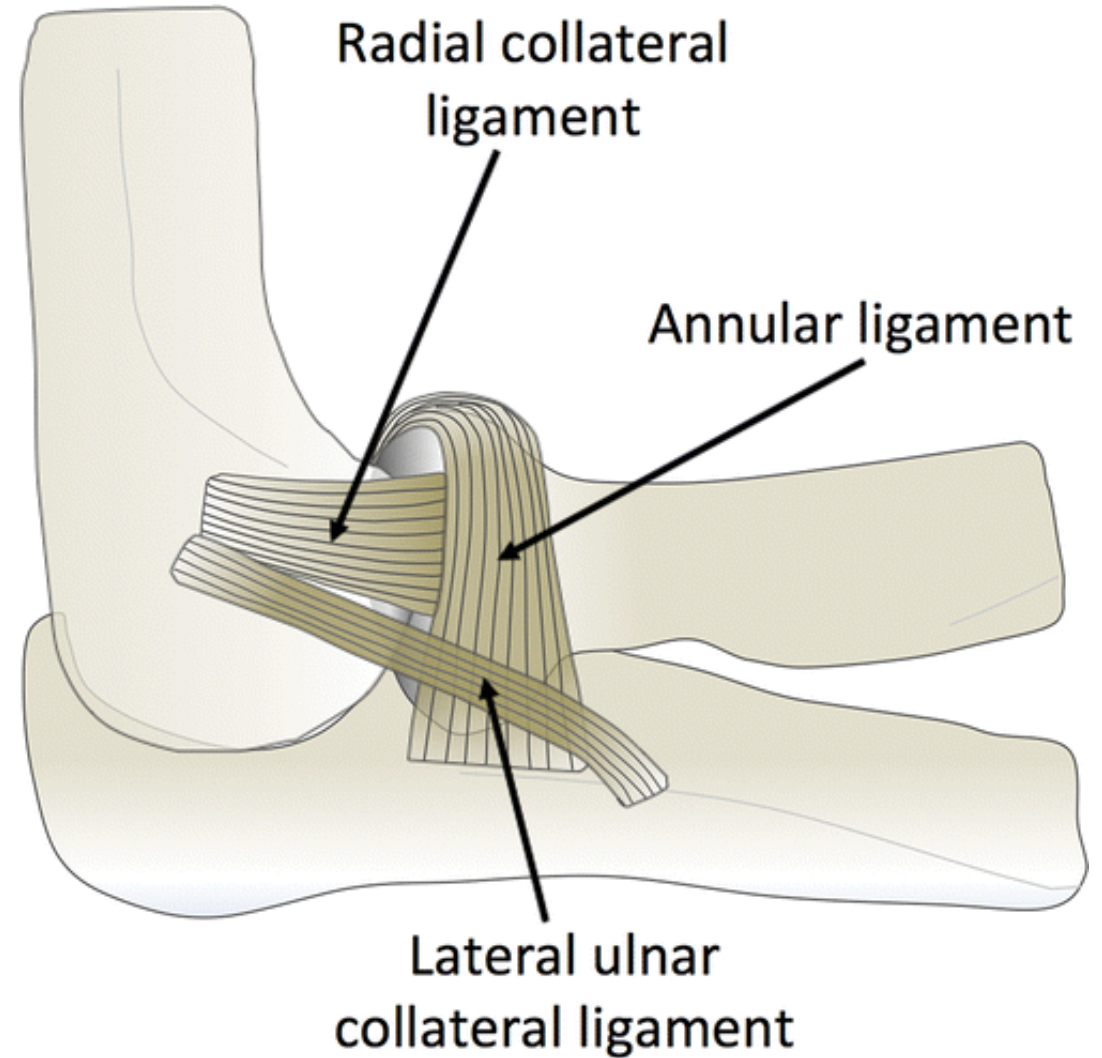

# “Lateral” ligament (complex)

radial collateral ligament



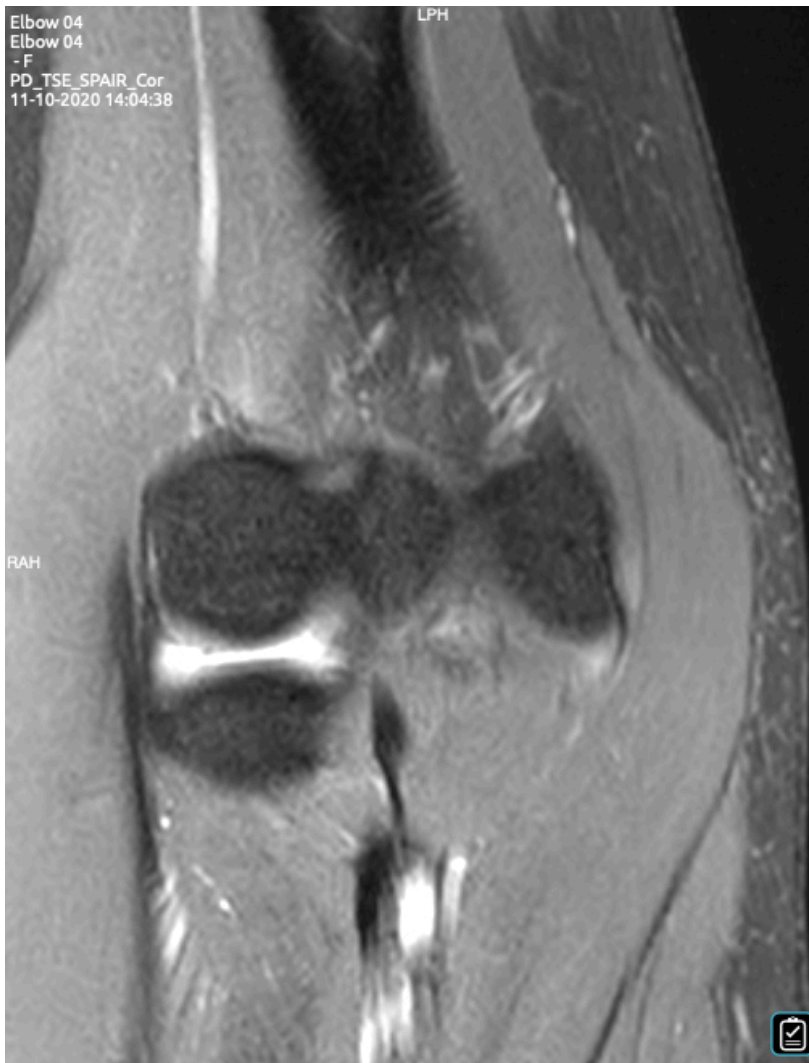

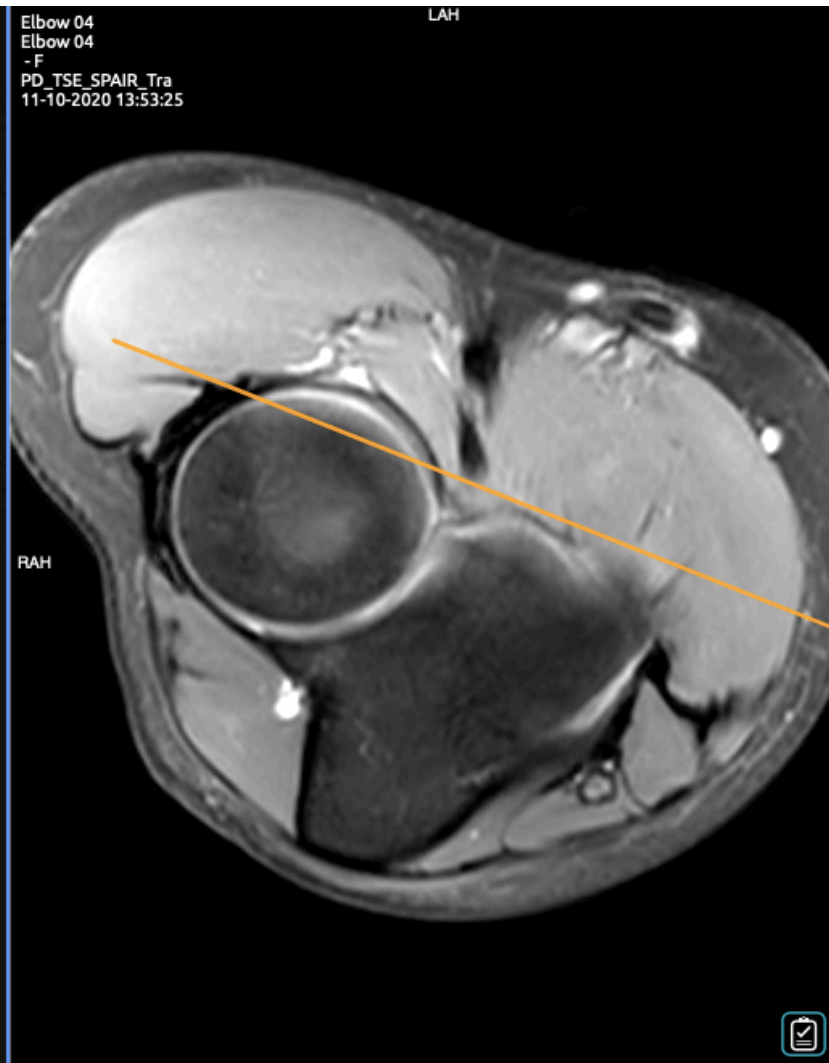

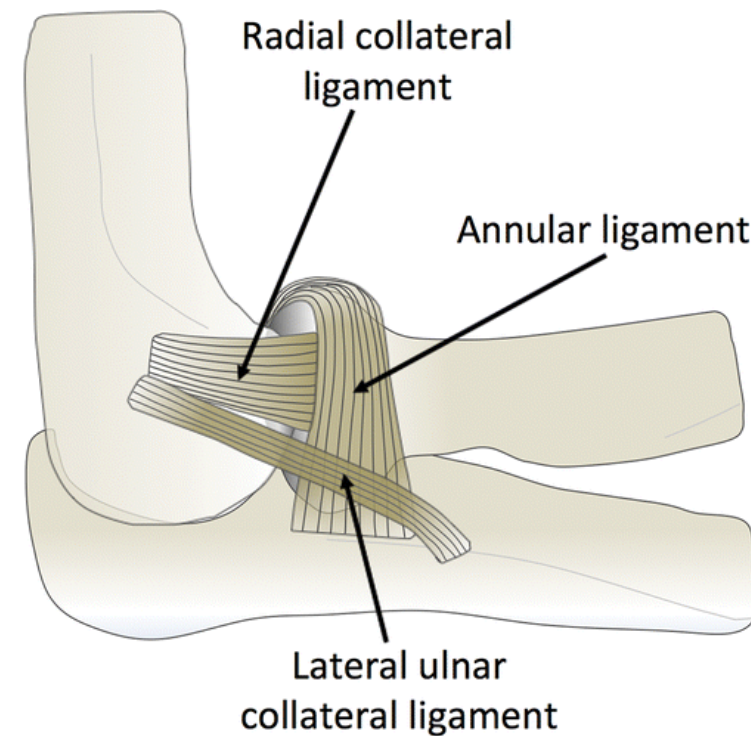

# "Lateral" ligament (complex)

lateral ulnar collateral ligament



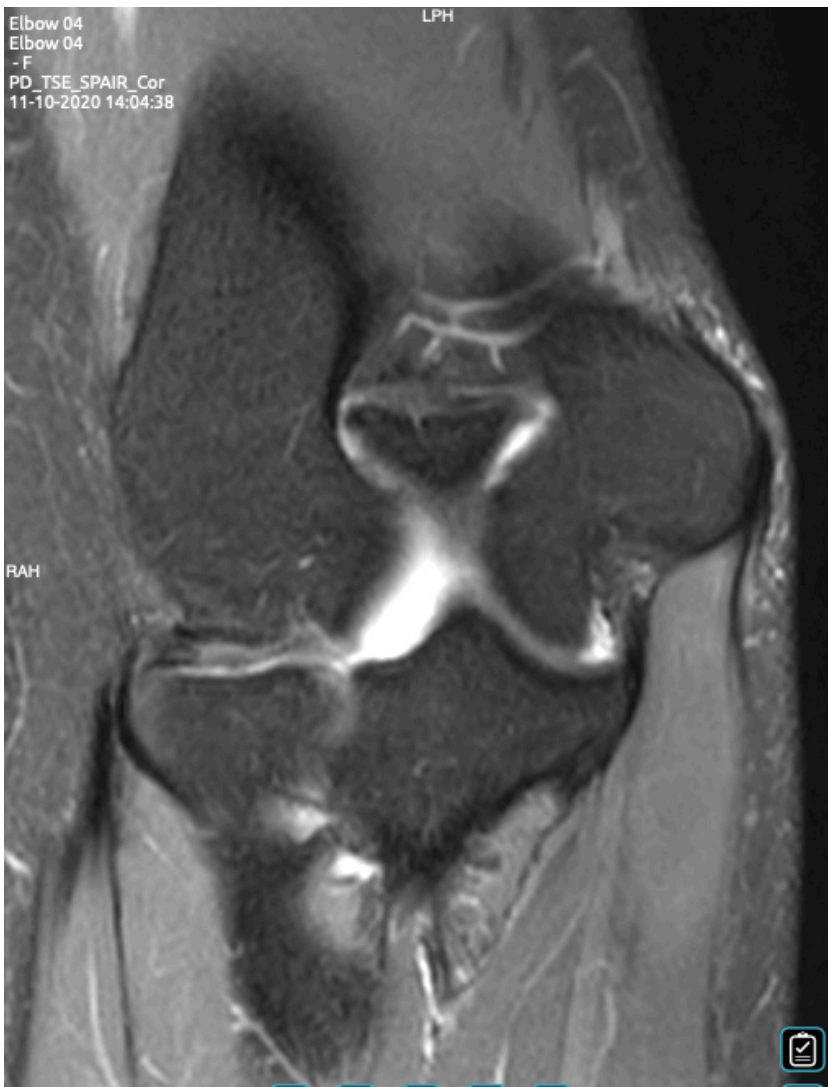

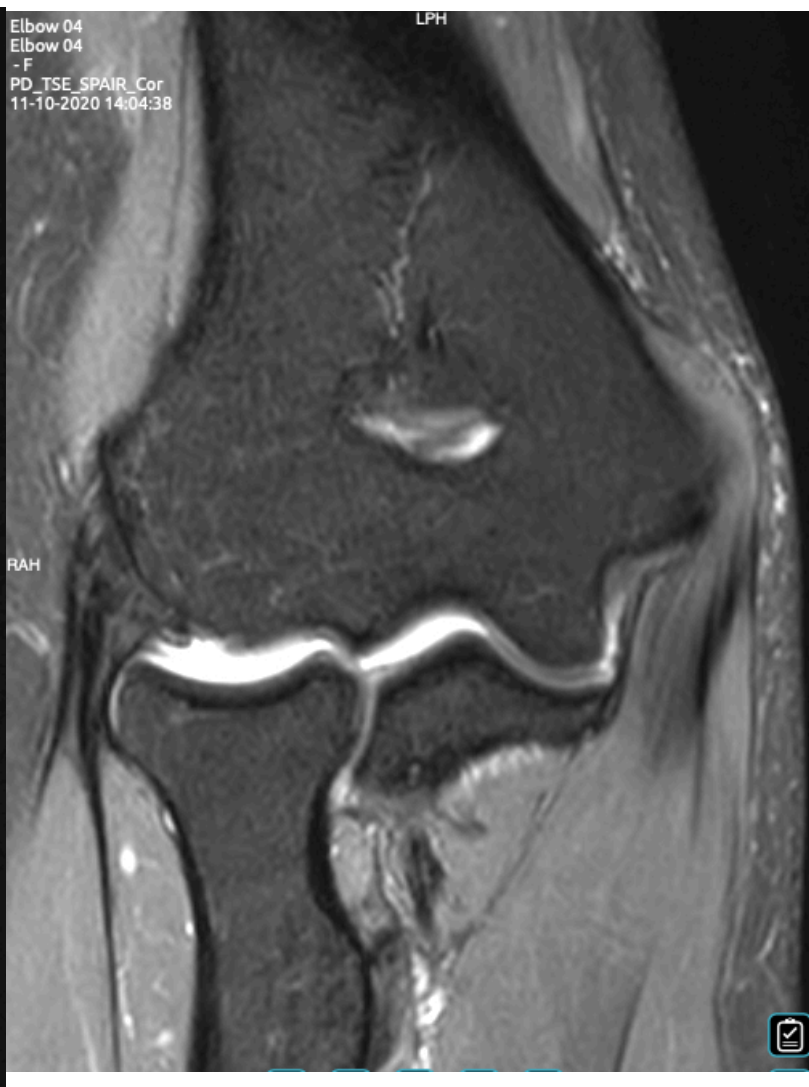

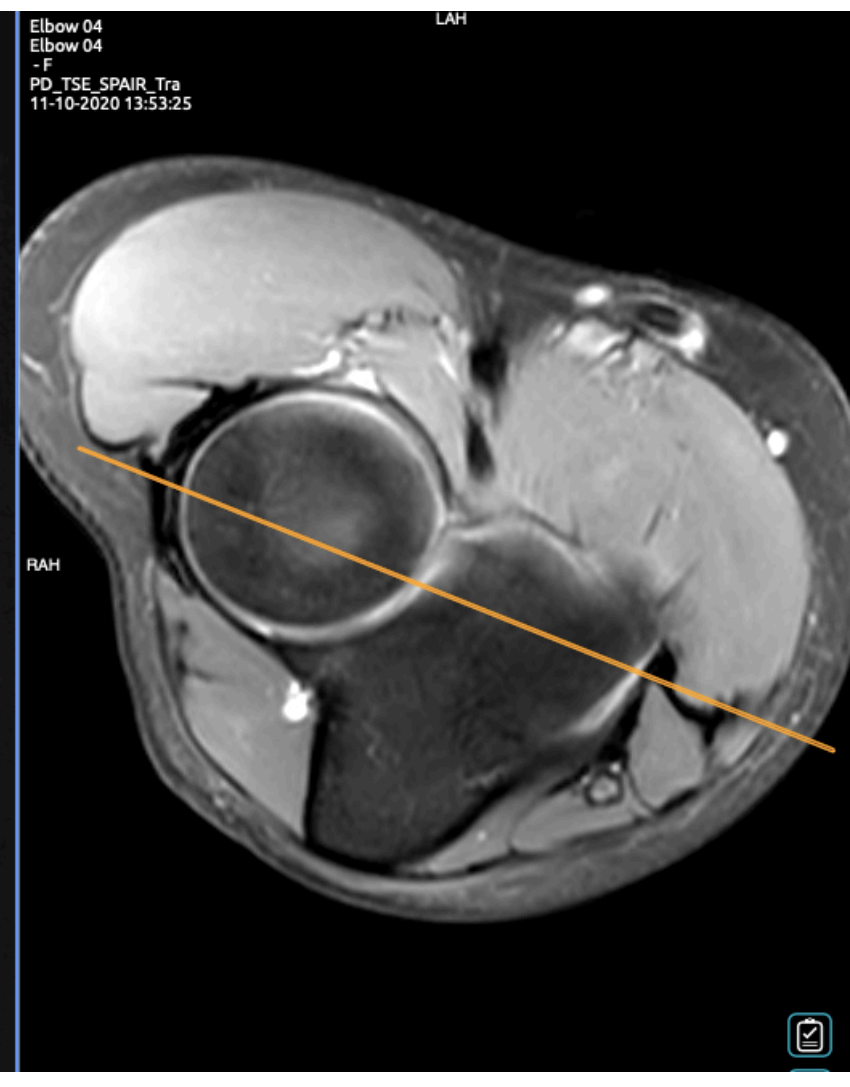

# Bicepssena



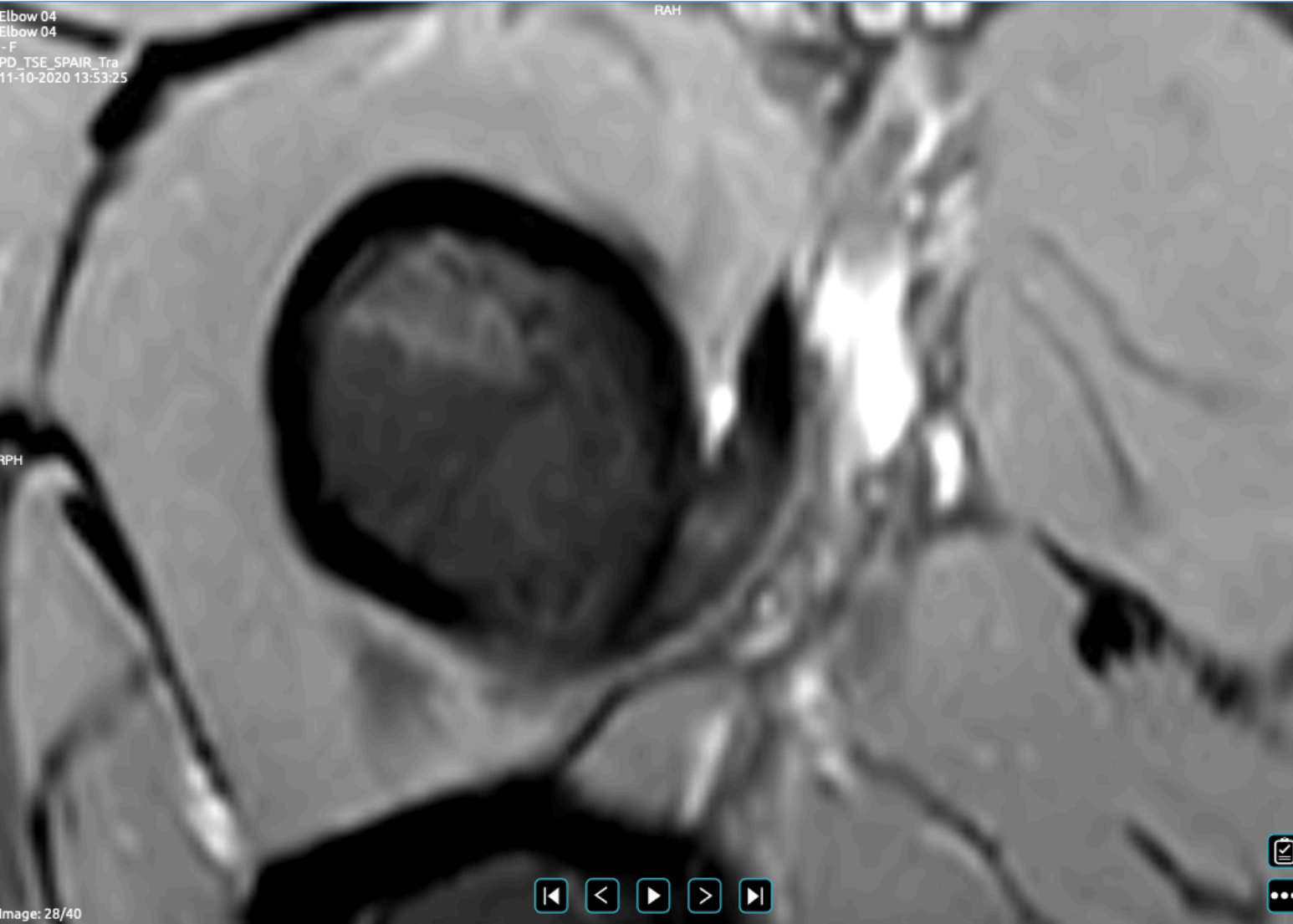

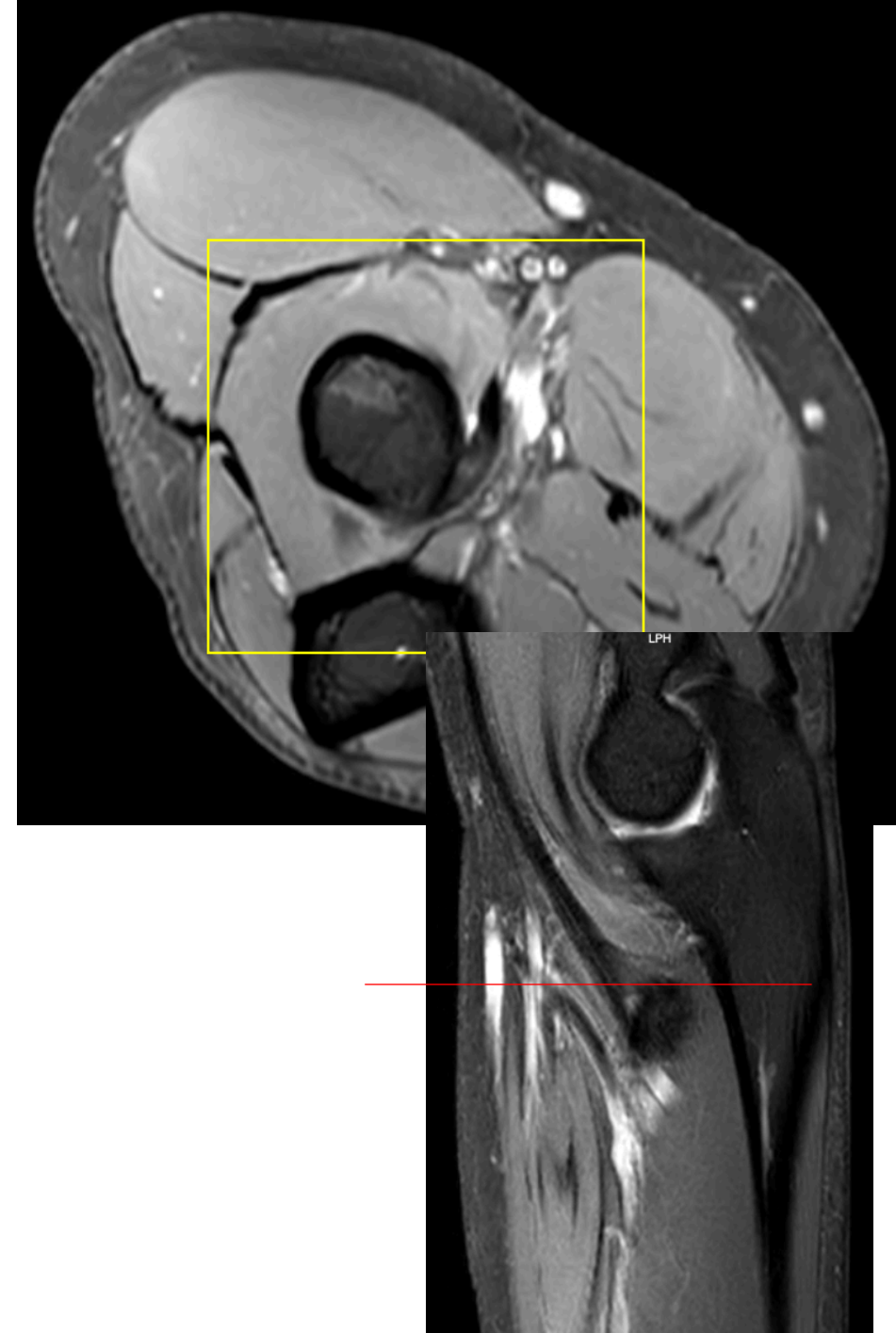

# Biceps brachii vs. lacertus fibrosus



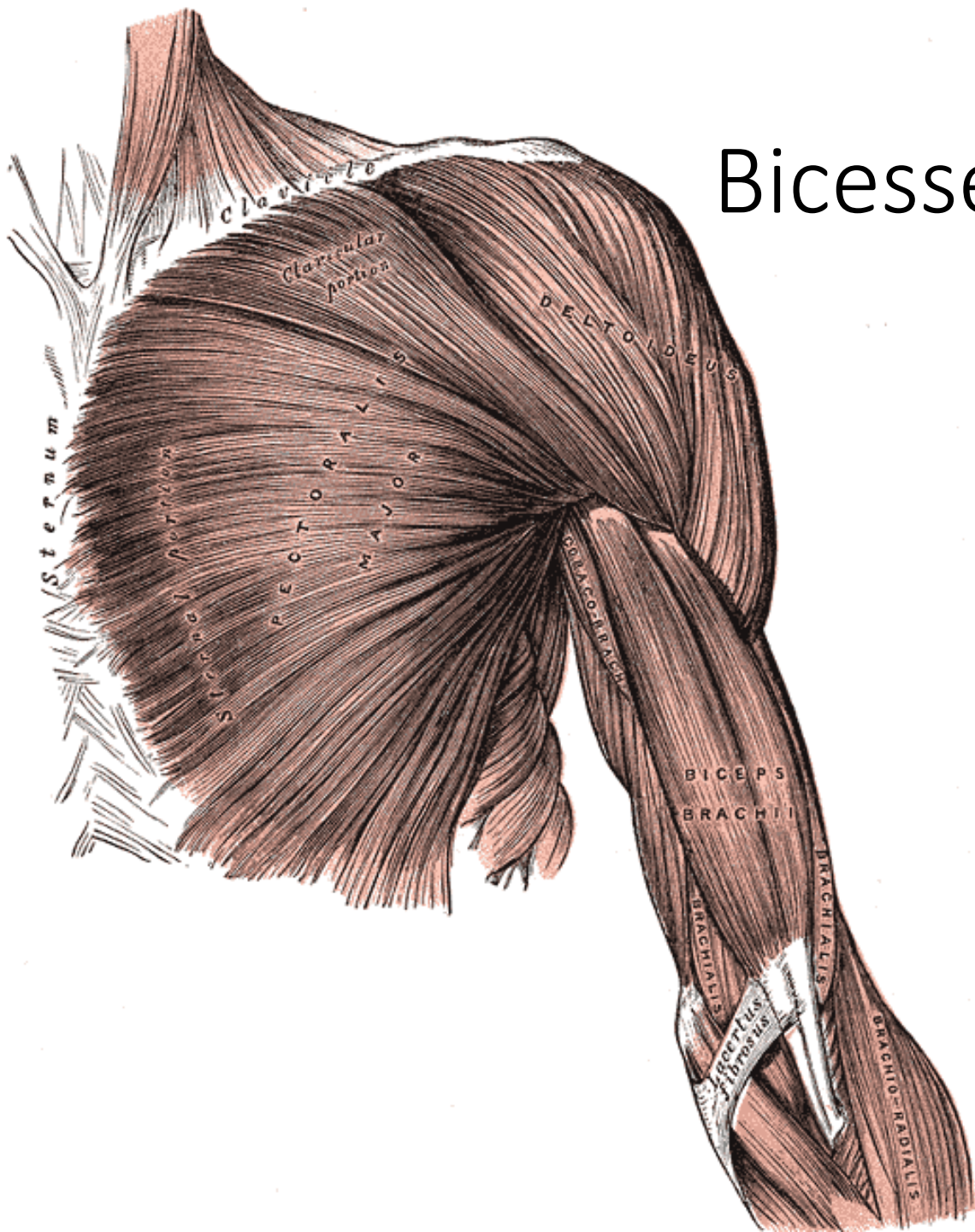

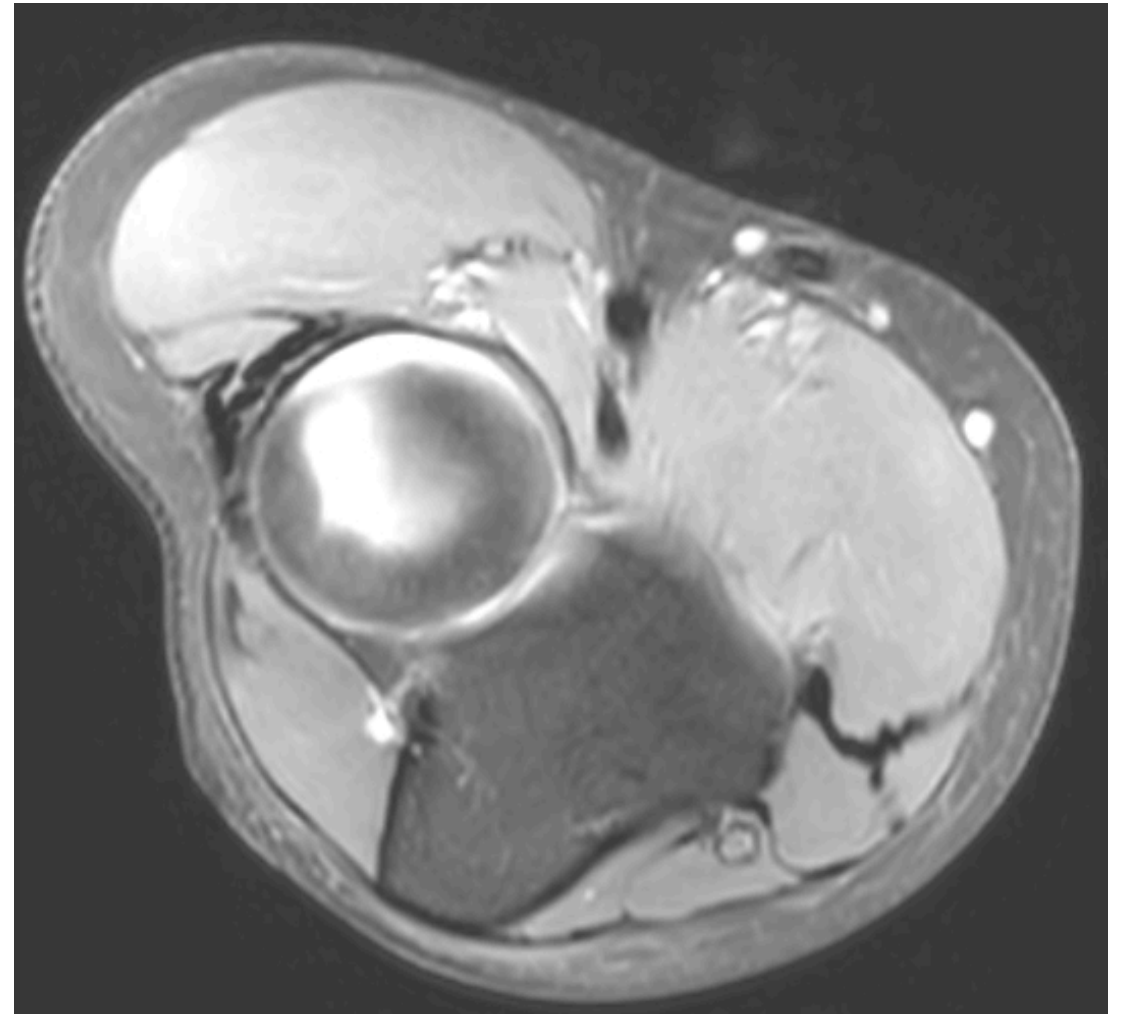

# Extensorensektor



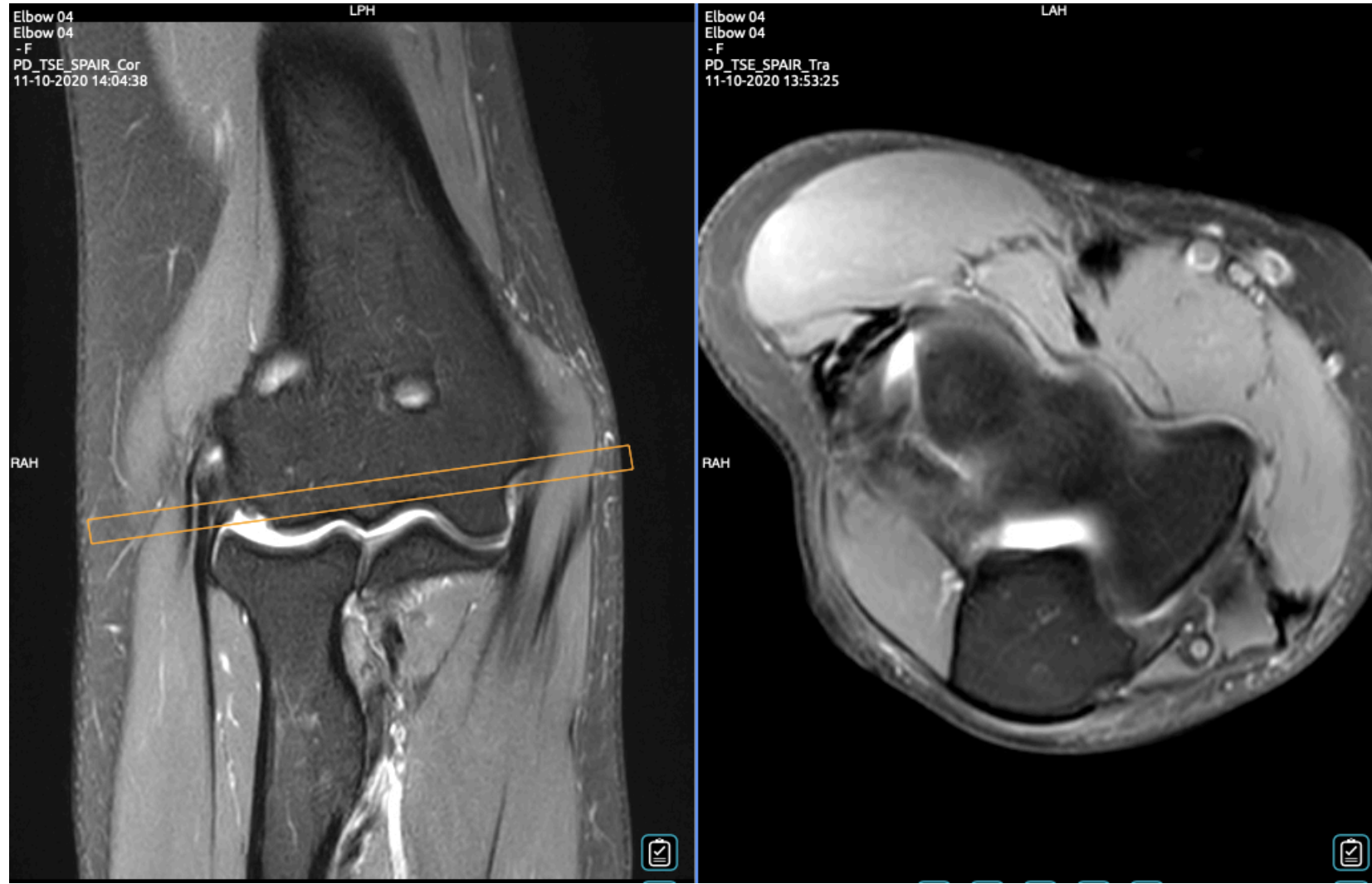

# Flexorsenor



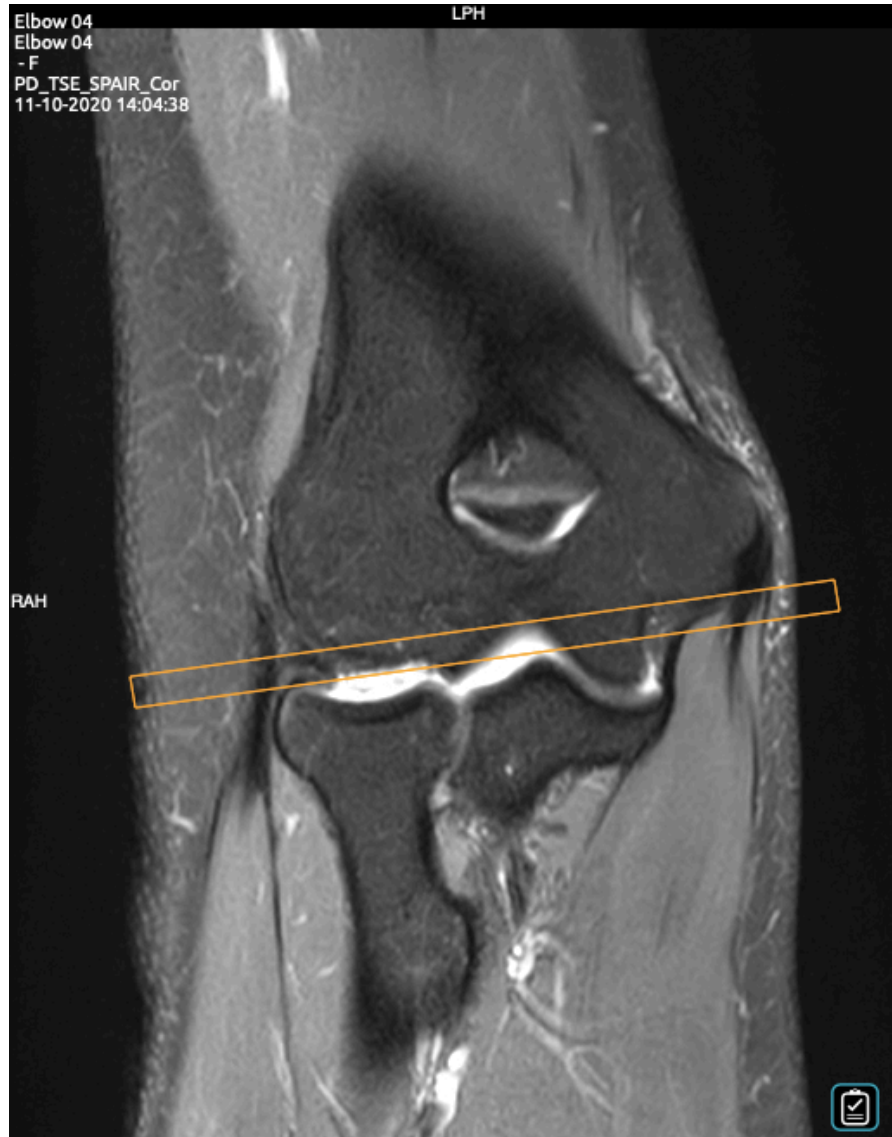

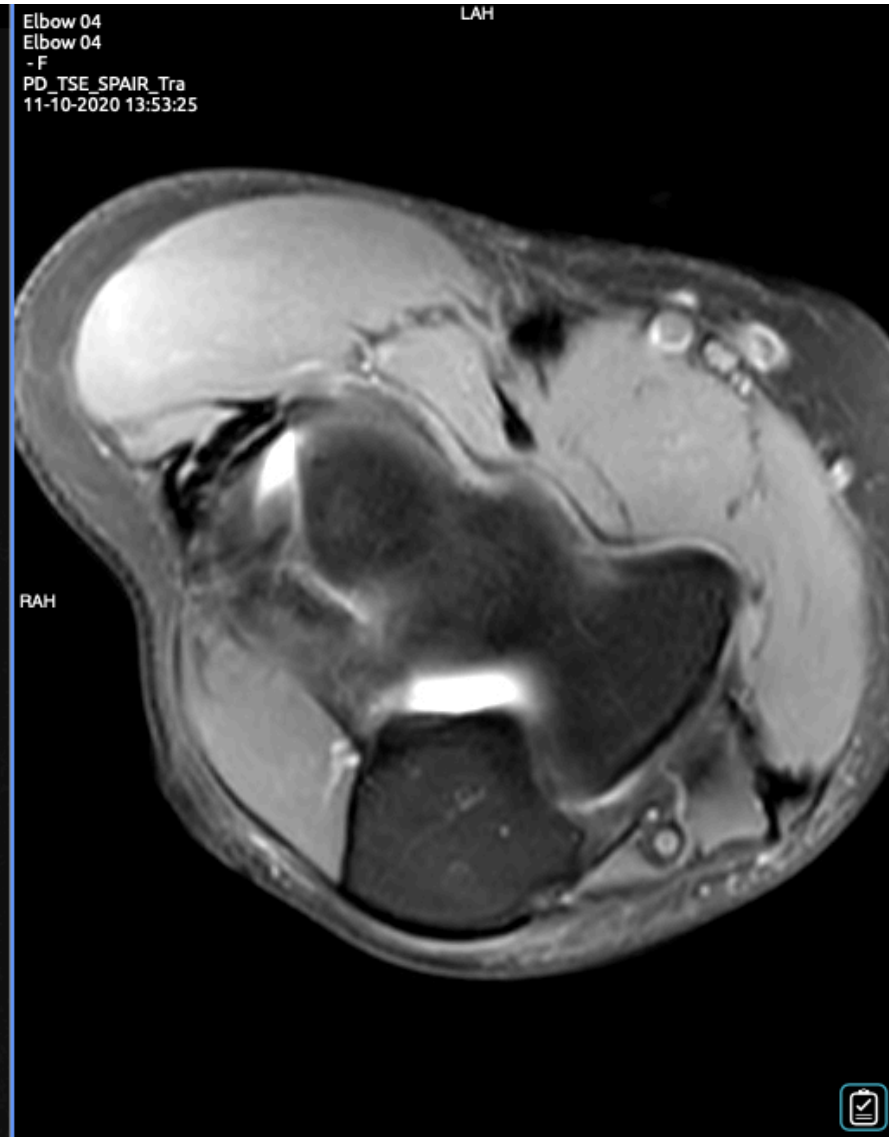

# Ulnarnerv



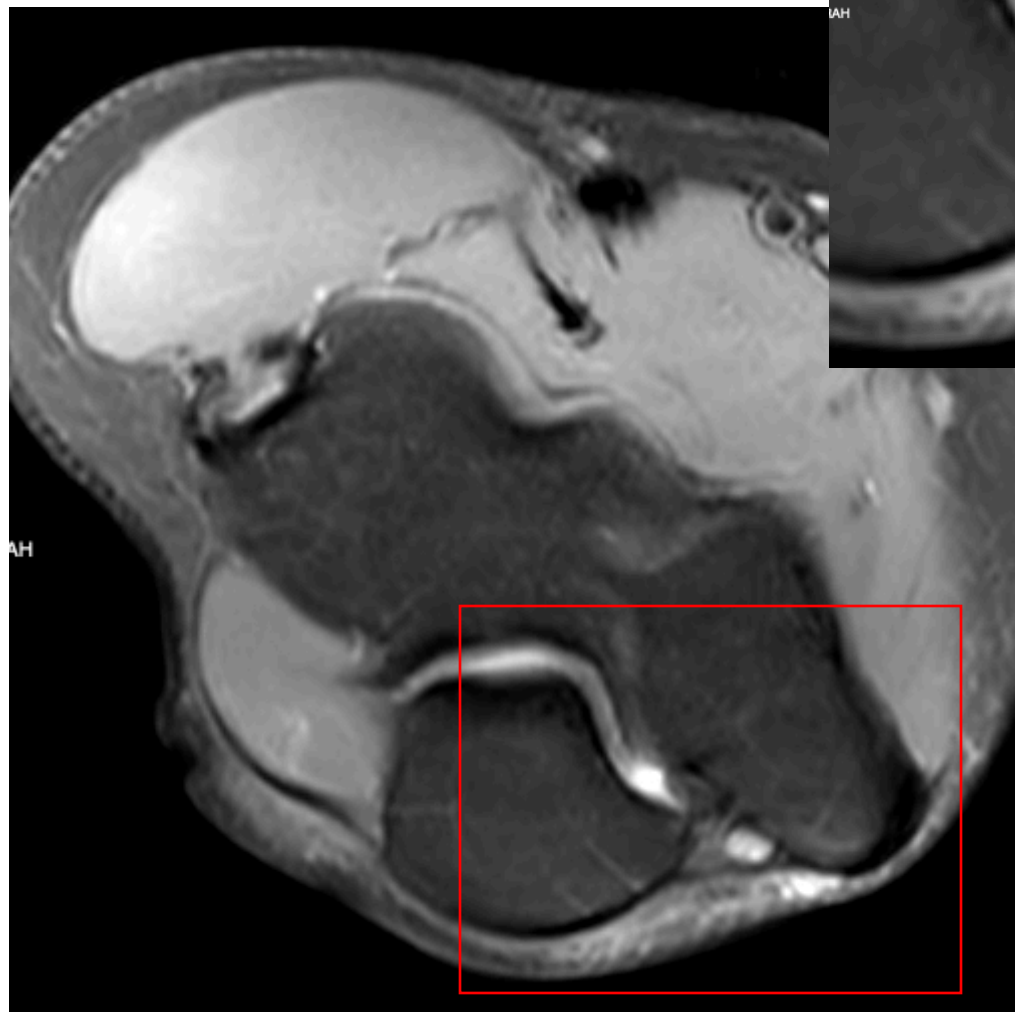

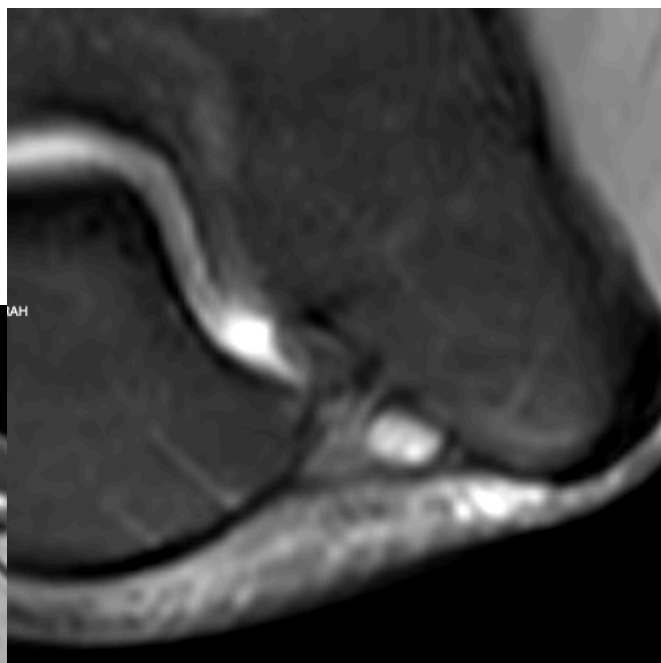

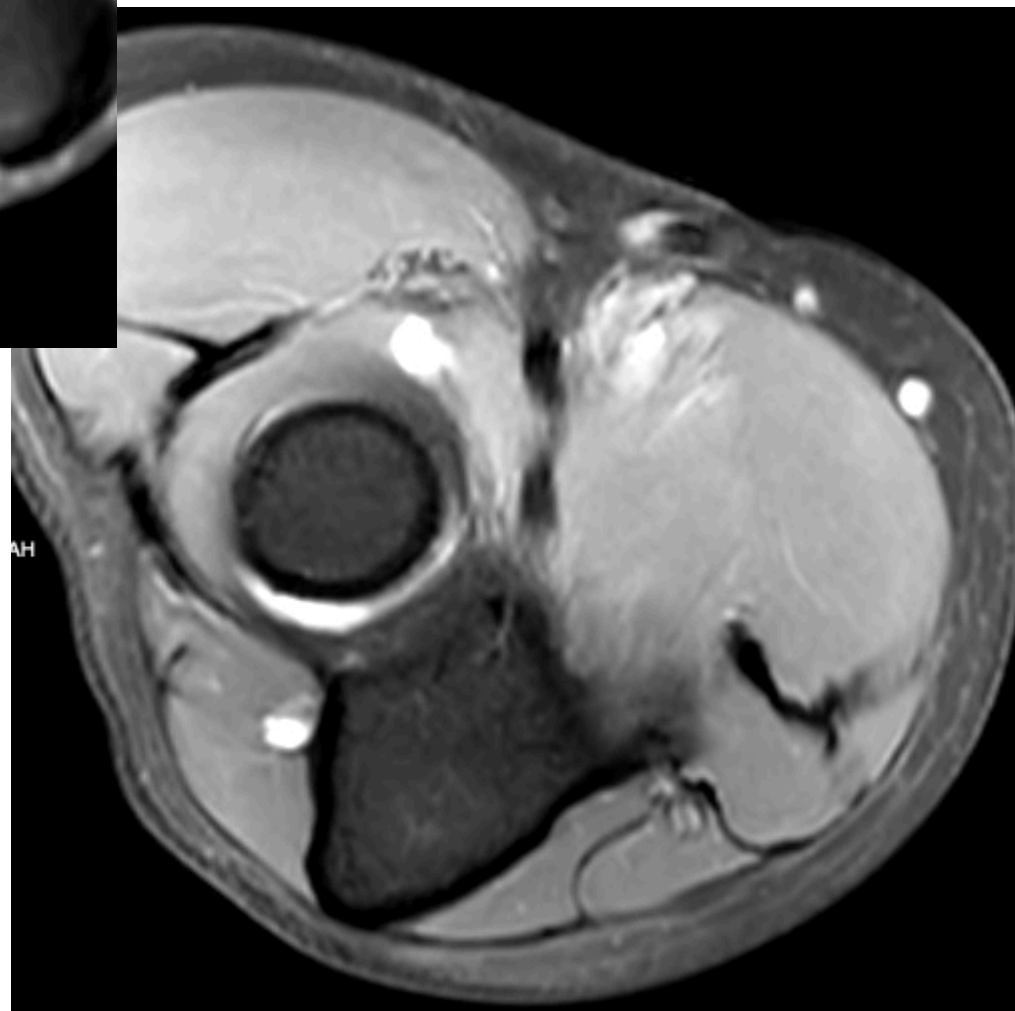

Tack!