Os acromiale



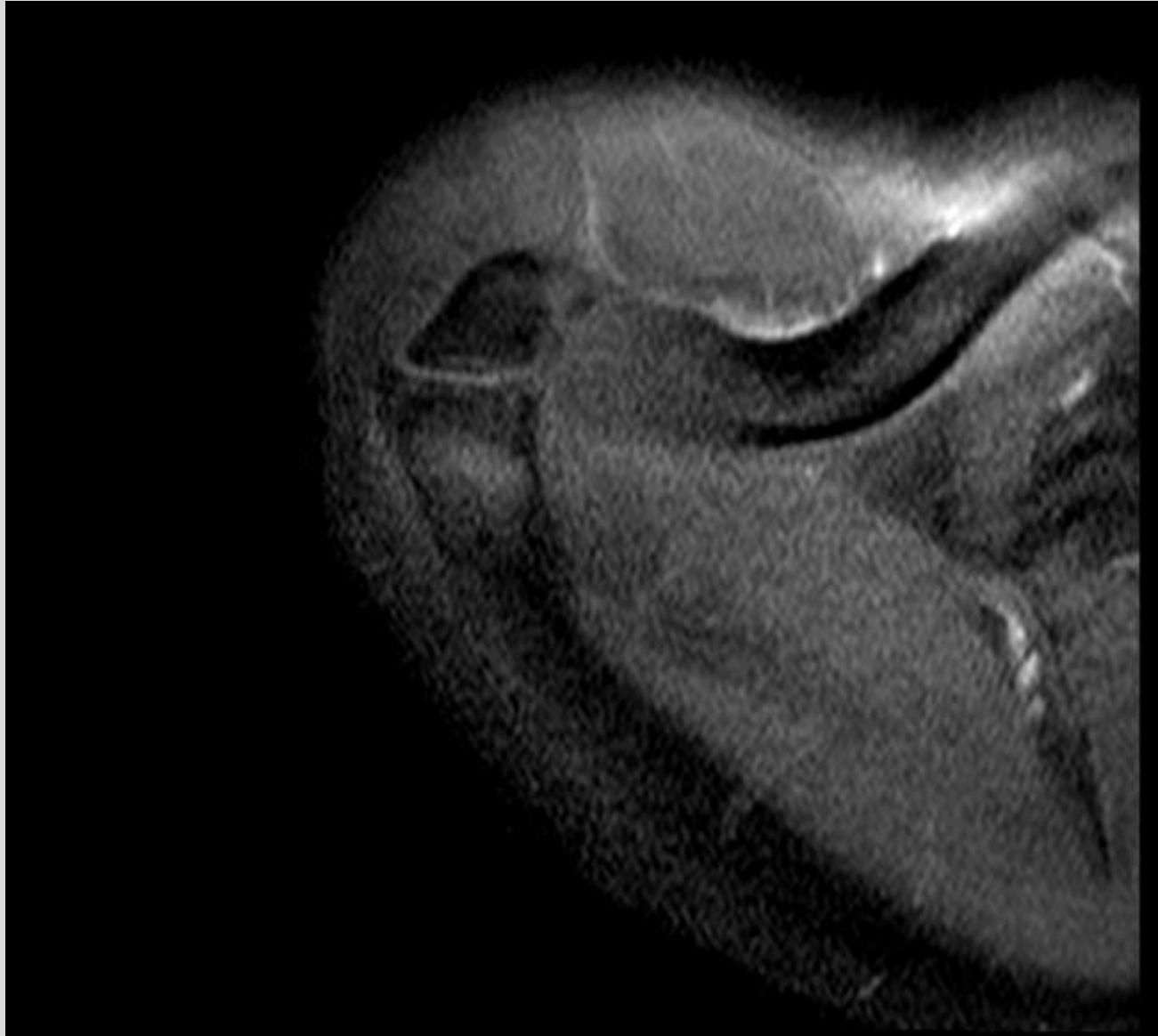

Rotator cable



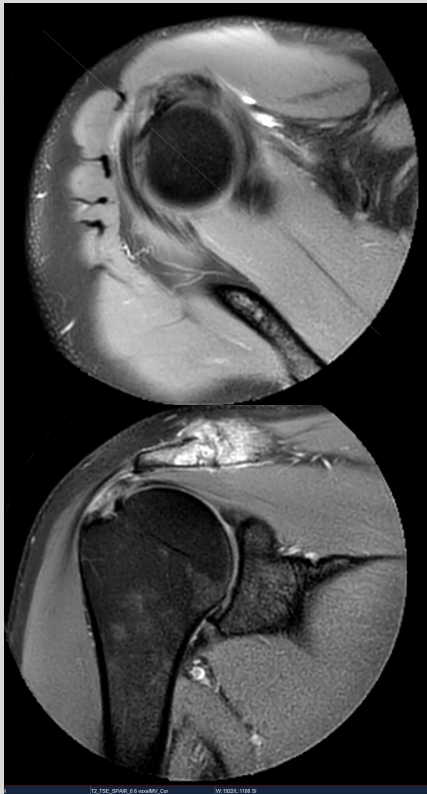

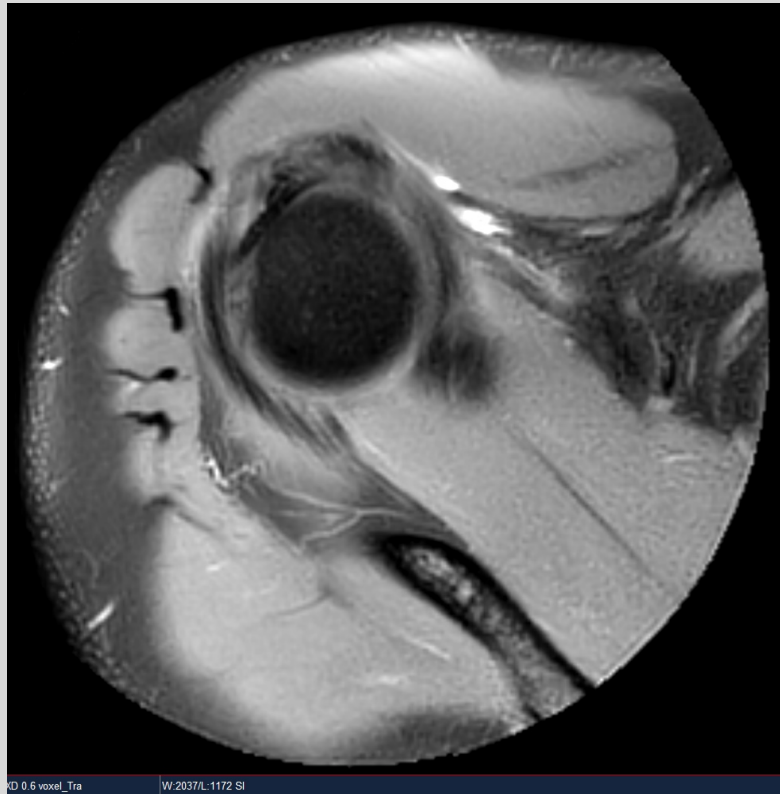

Labrum



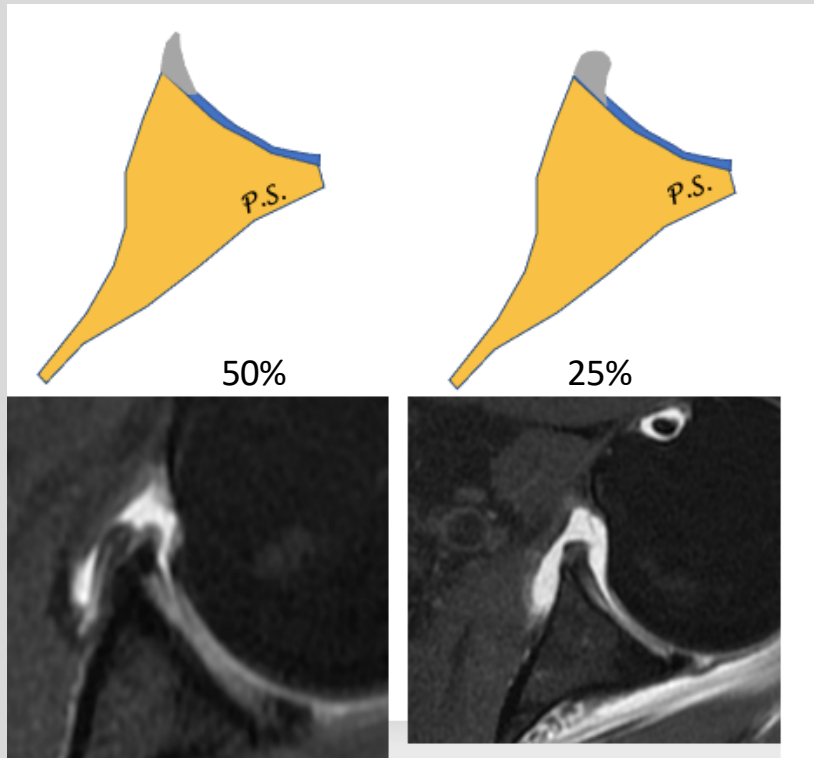

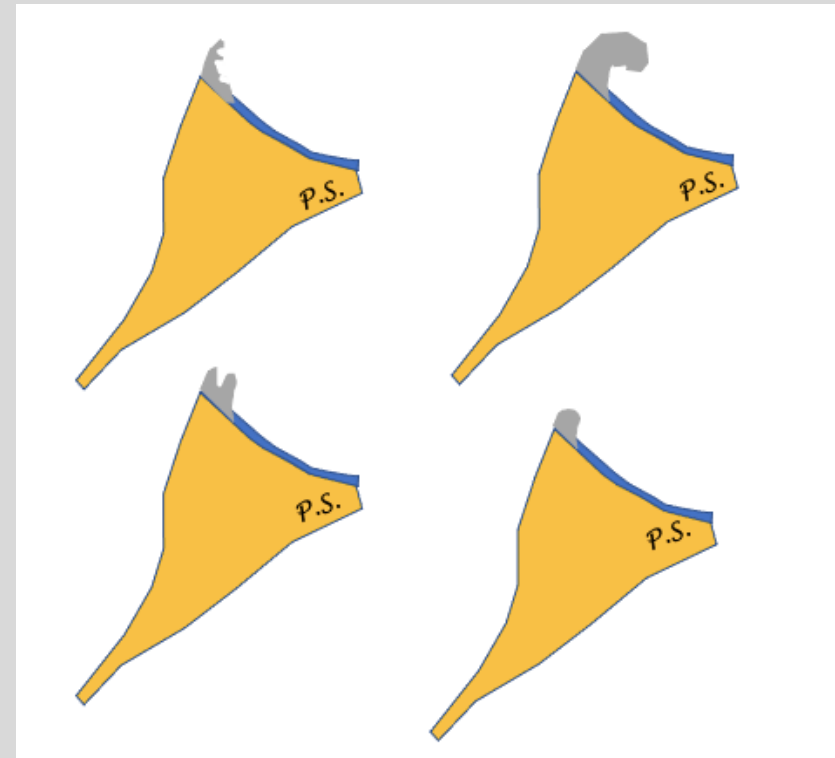

Cases på PostDicom

Tips:

- <https://radsource.us/developmental-variants/>

MRI Web Clinic — October 2009

Developmental Variants

Ingrid Kjellin, M.D.

Clinical history: An 8 year old gymnast who injured the knee 5 days ago presents with posterior knee pain. (1a) T1 and (1b) fat suppressed proton density-weighted sagittal images are provided.

What is the finding? What is your diagnosis?





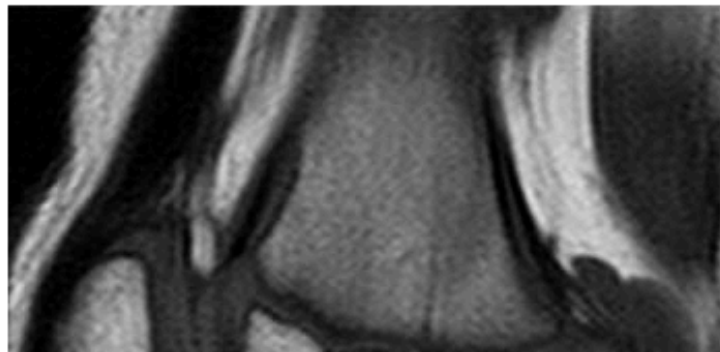

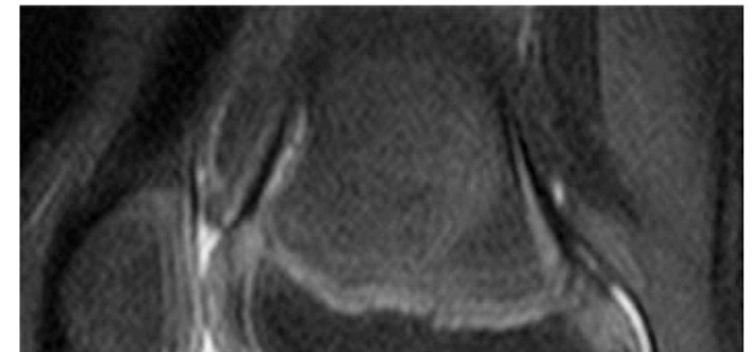

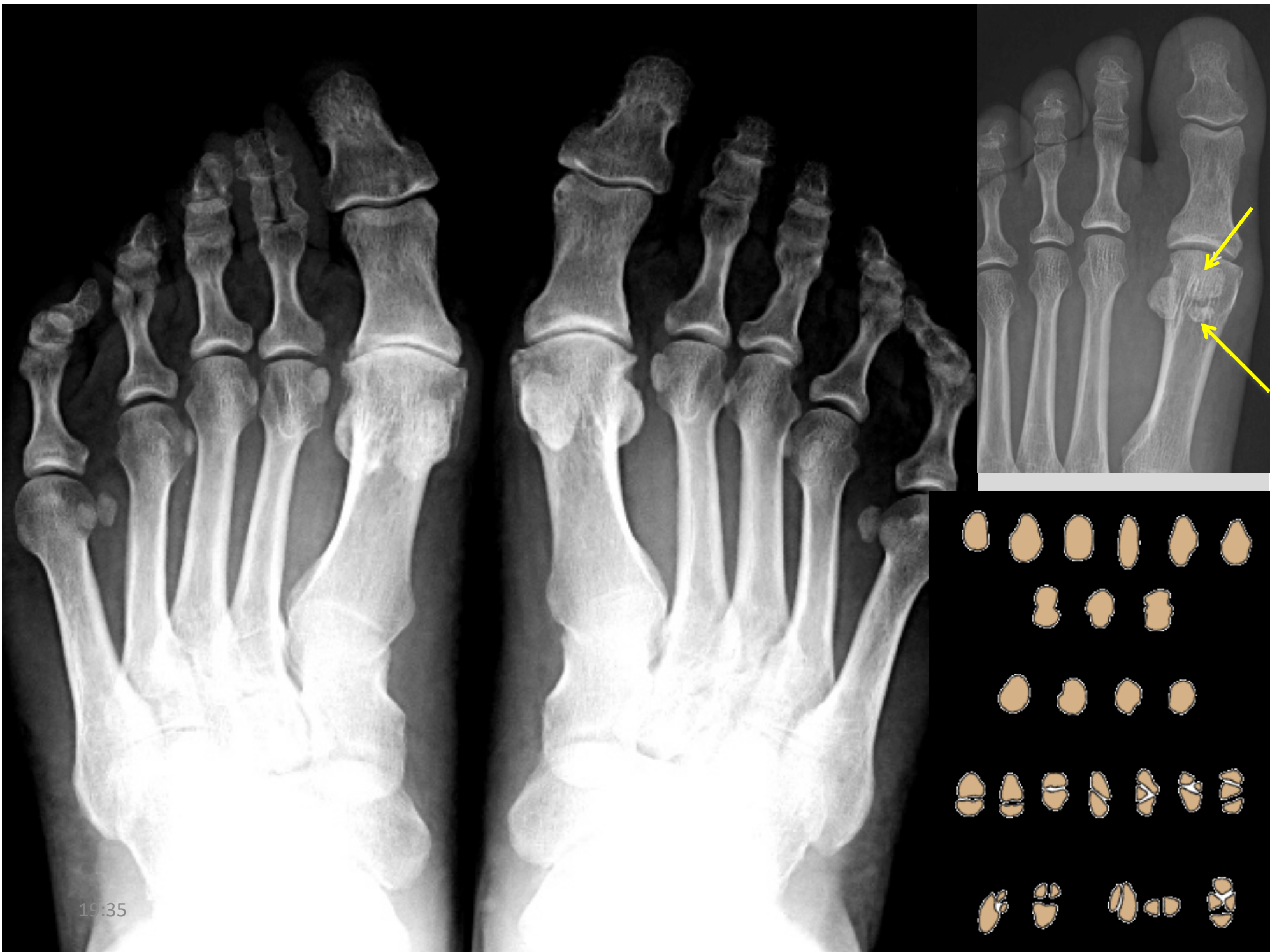

Accesoriska ben



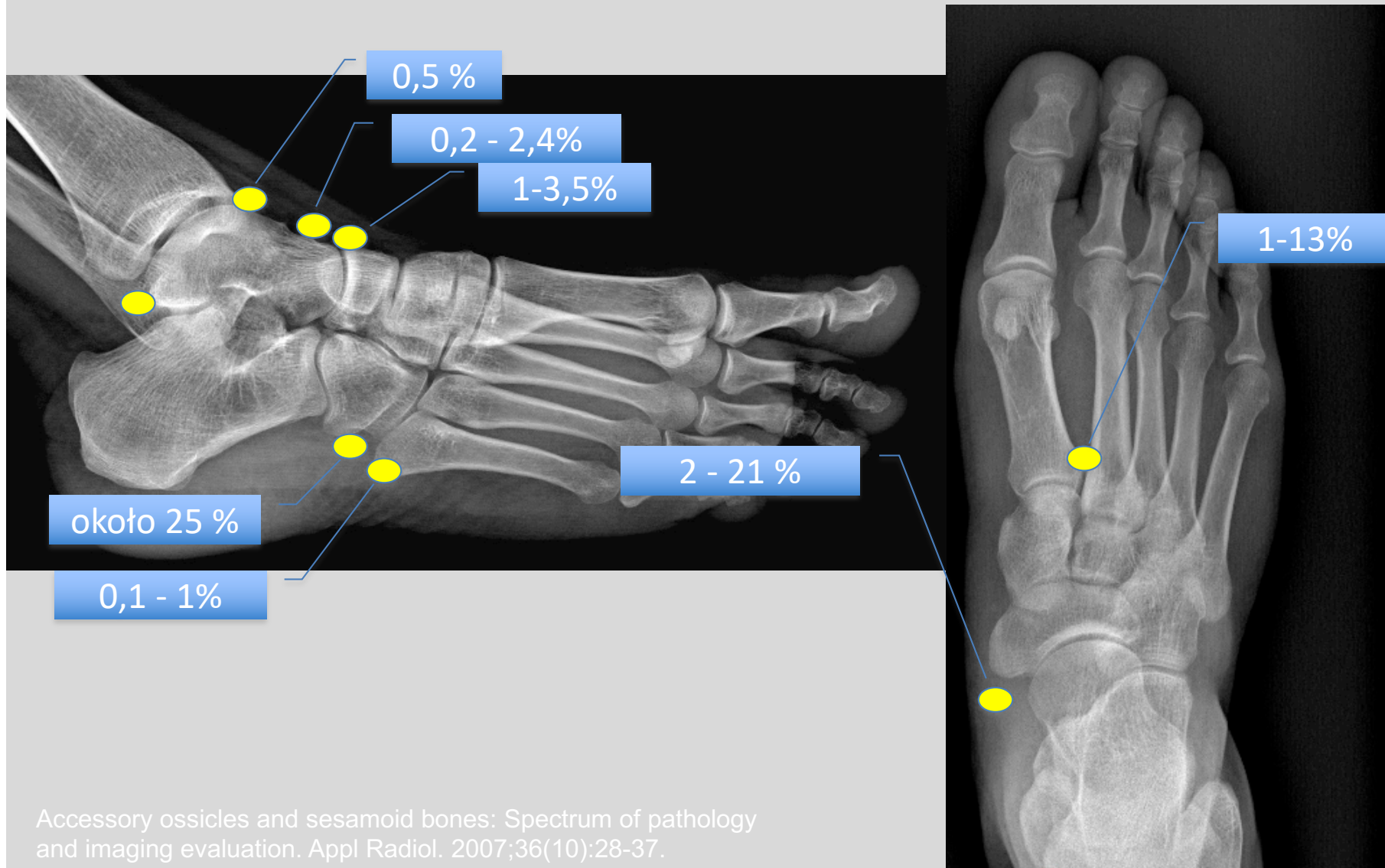

Accessory ossicles and sesamoid bones: Spectrum of pathology and imaging evaluation. Appl Radiol. 2007;36(10):28-37.

Mest vanlig

- posterior ankle impingement syndrome
- *os peroneum* syndrome
- os navicular accessorium syndrome
- *os intermetatarsaleum* syndrome



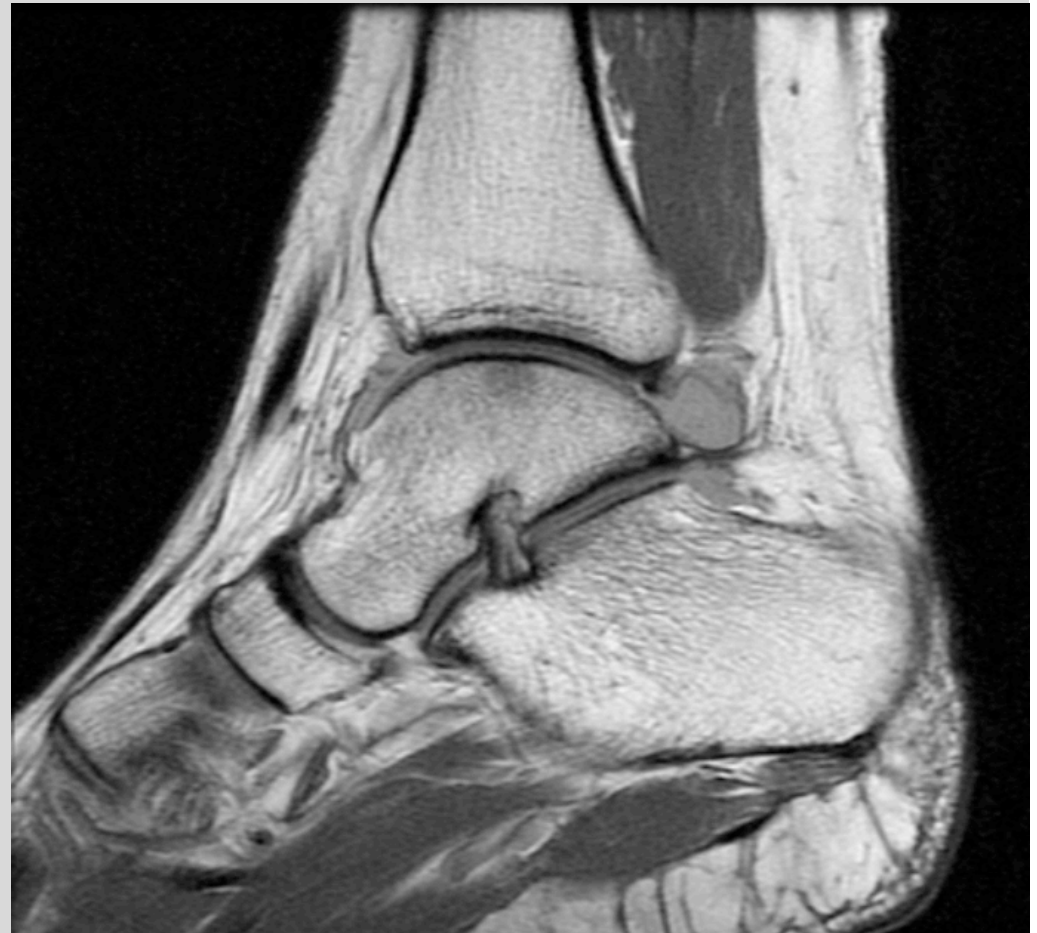

Os trigonum

varianter både i form och storled



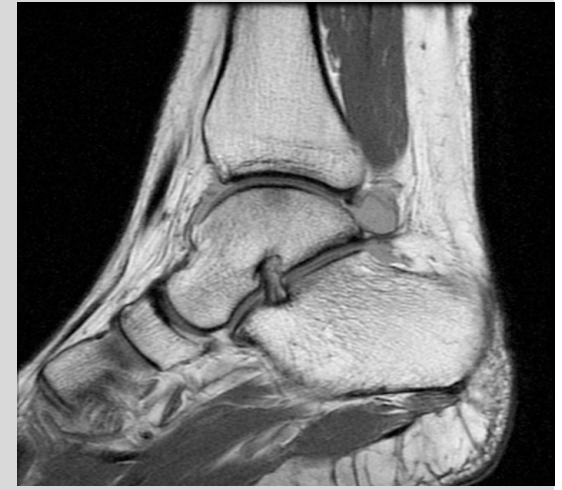

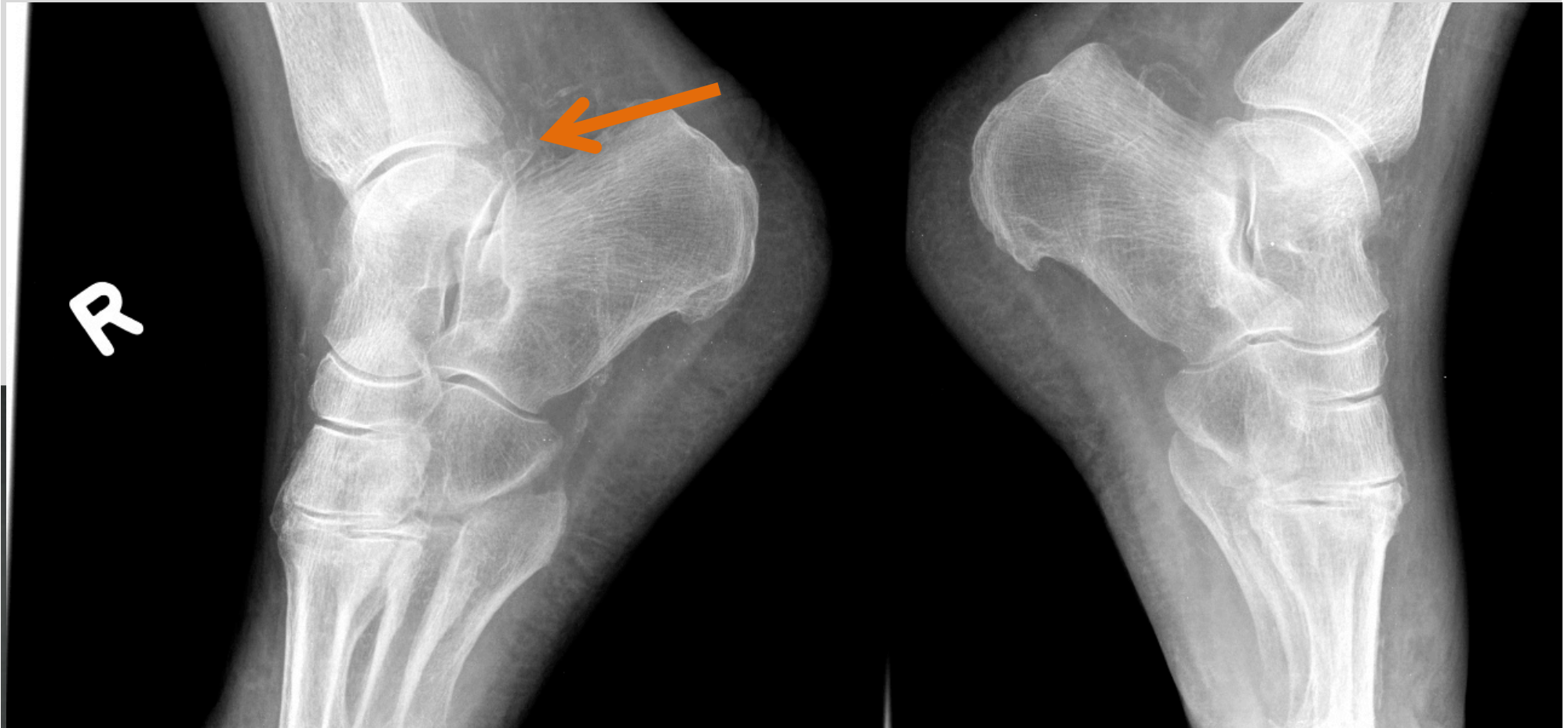

R

Os trigonum



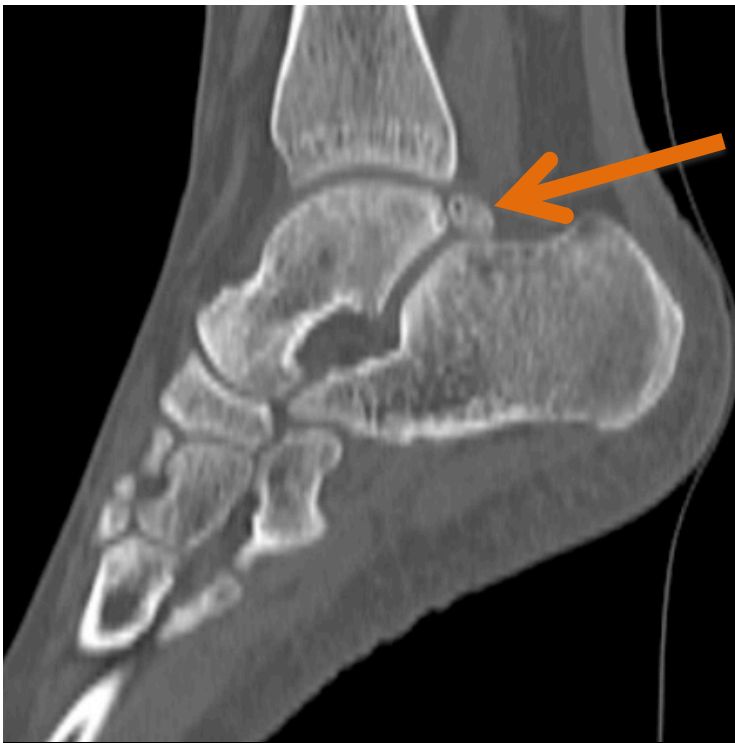

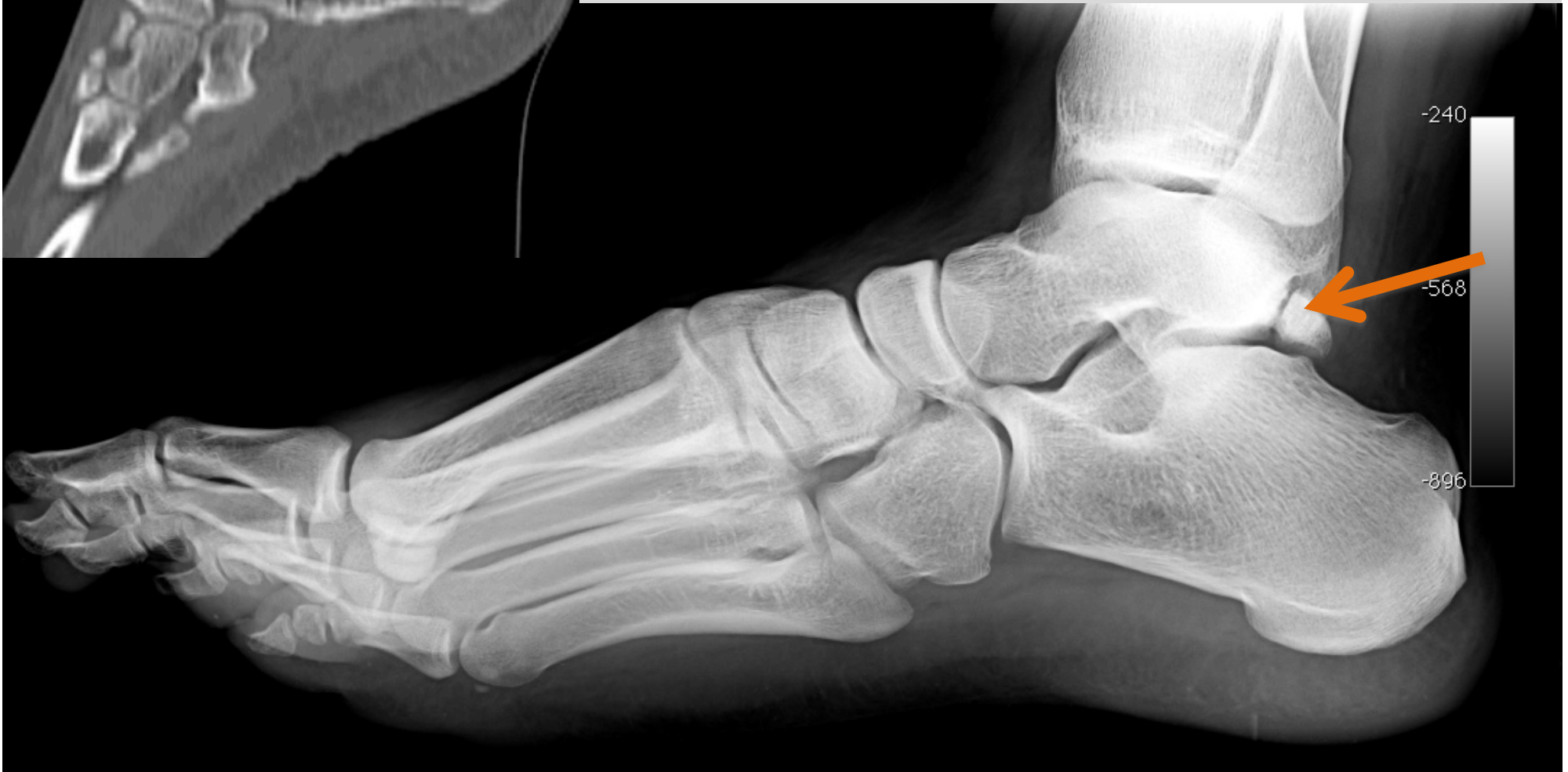

„os trigonum syndrome“

- sällsynt
- posterior ankle/tibial syndrome-impingement
- Smärta uppstår vid plantarflexion

